RUTGERS
New Jersey Medical School

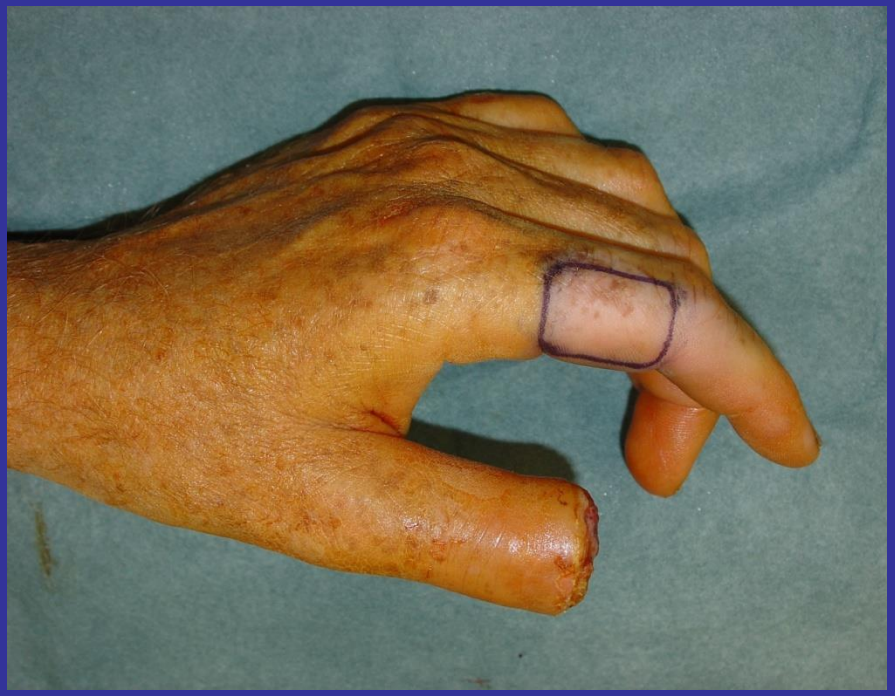
How I Am Trying to Match Aesthetic and Functional Requirements in Reconstructive Surgeries of the Extremities



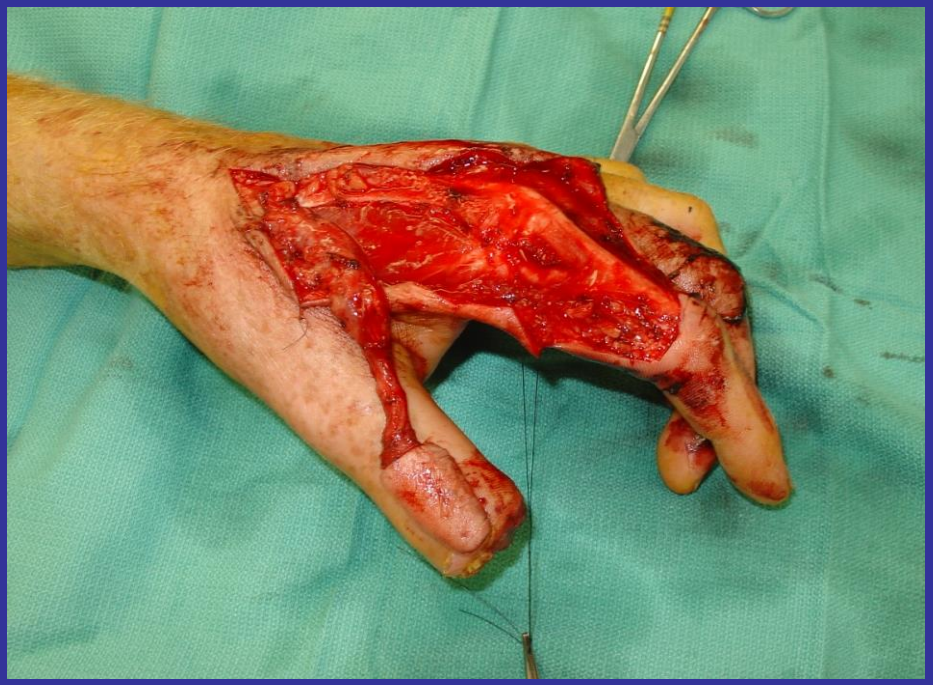
Ramazi O. Datiashvili, MD, PhD
Professor of Surgery
Department of Surgery
Division of Plastic Surgery

52 y/o male, traumatic amputation of distal phalanx

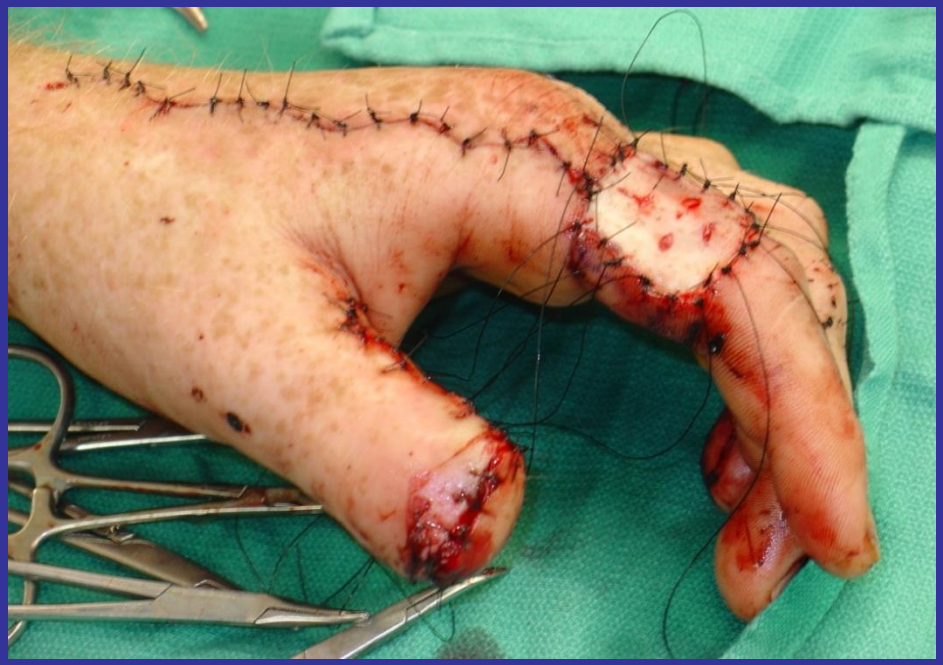






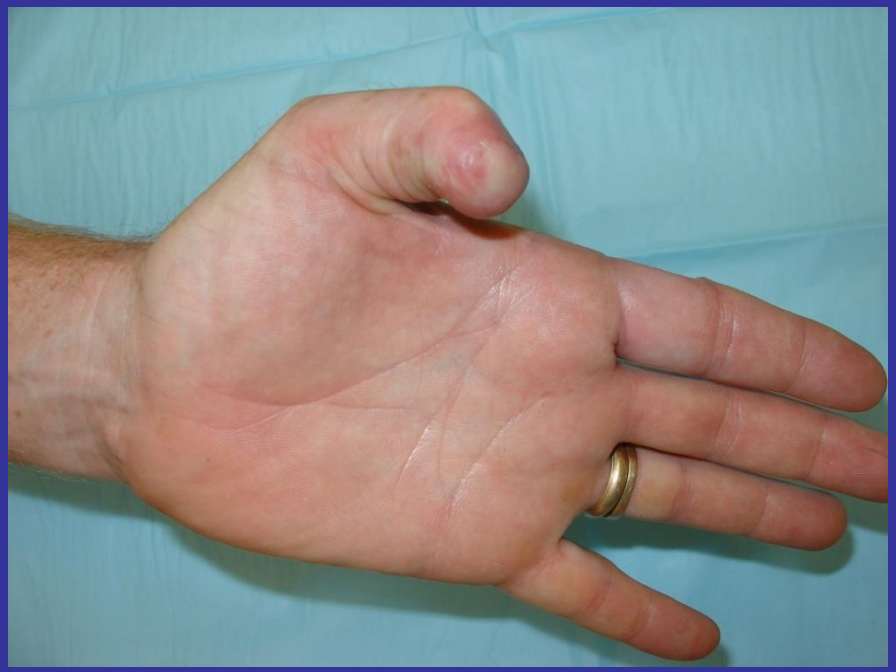










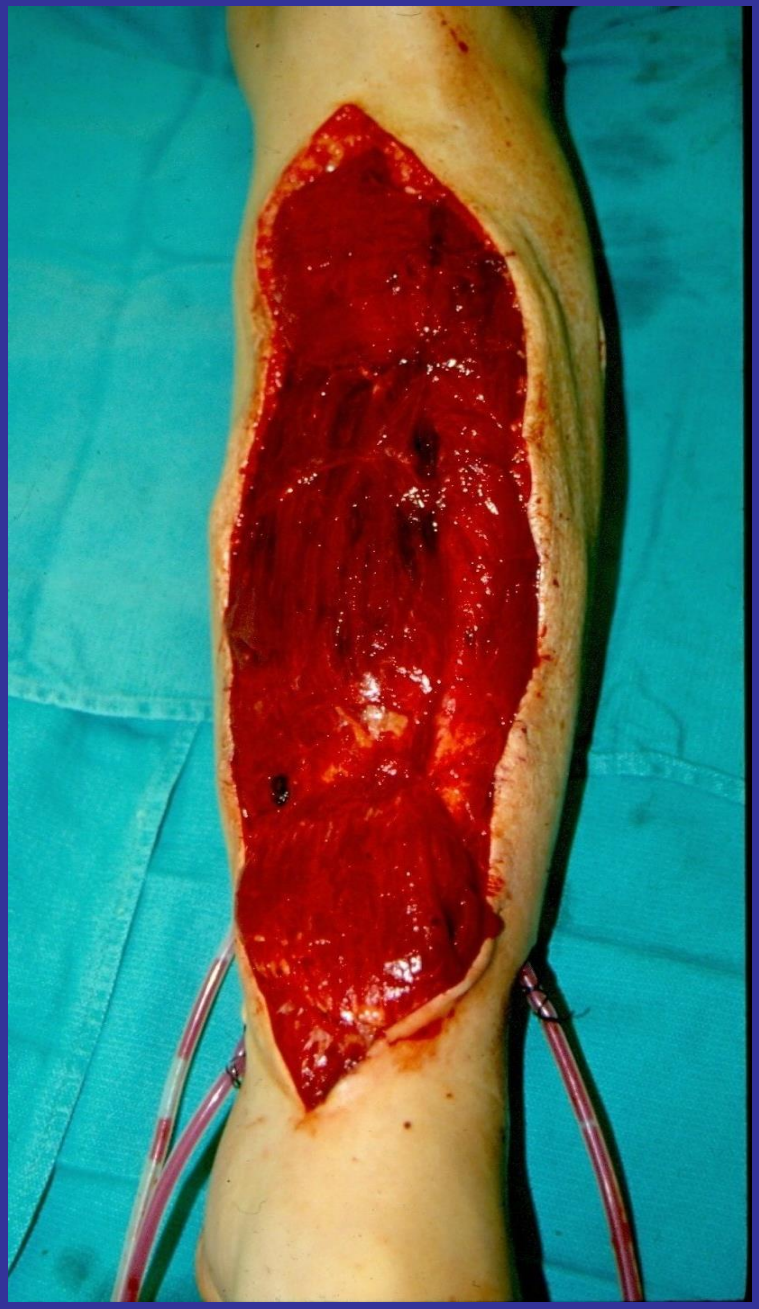




46 y/o female with Ewing's sarcoma of the tibia










L

1 year postop



8 years postop



16 y/o female, Ewing's sarcoma of the tibia

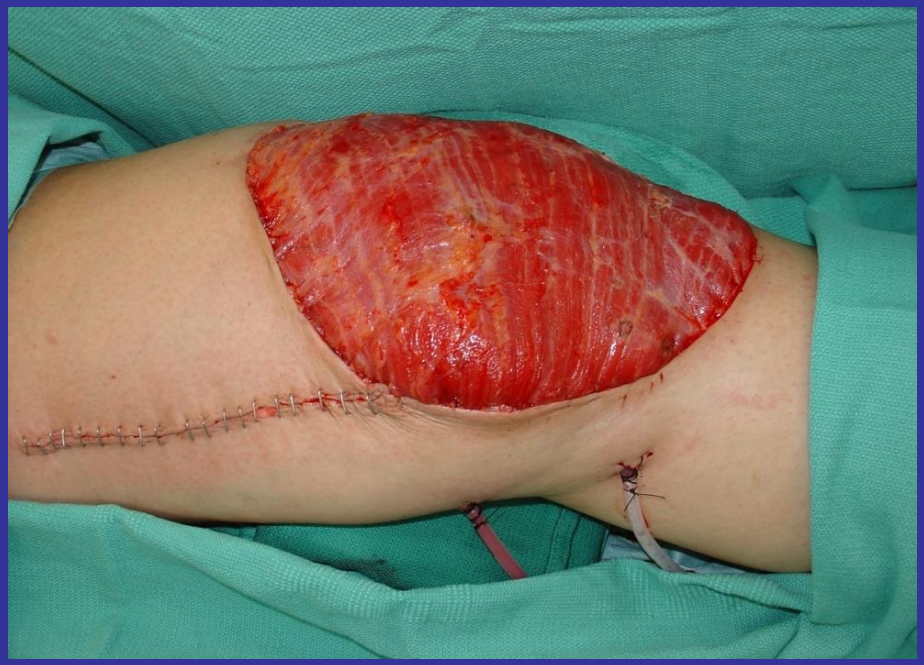






38 y/o female, knee soft tissue sarcoma













55 female with medial malleolus fracture and osteomyelitis









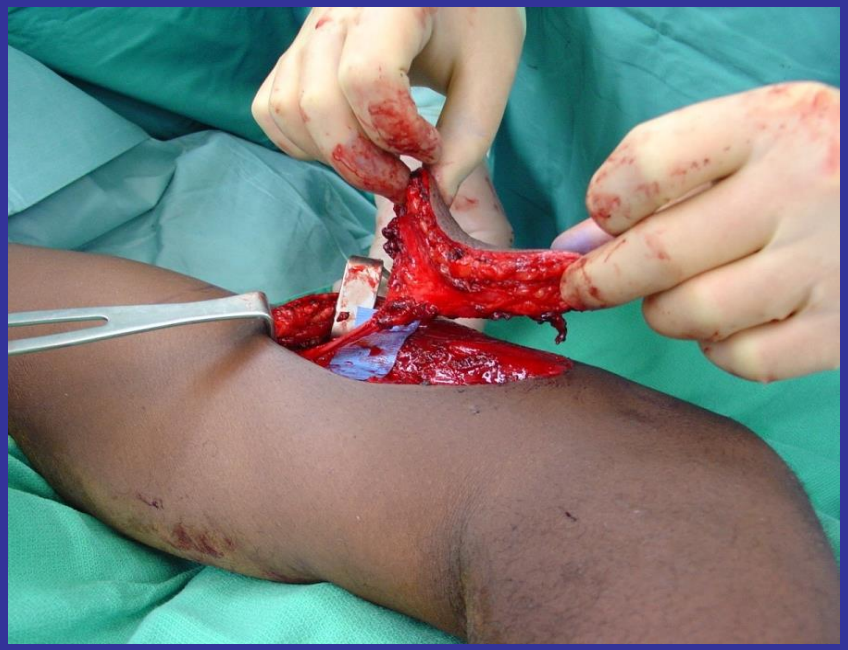




45 y/o male, open wound with exposed median nerve













52 y/o male, traumatic avulsion of the pulp, right thumb















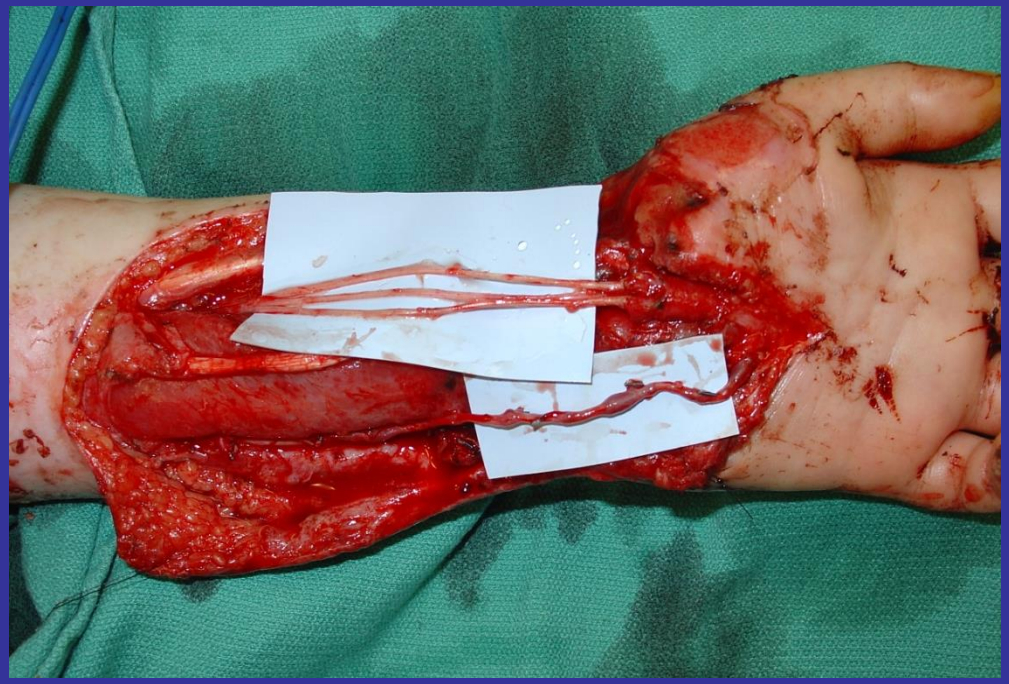


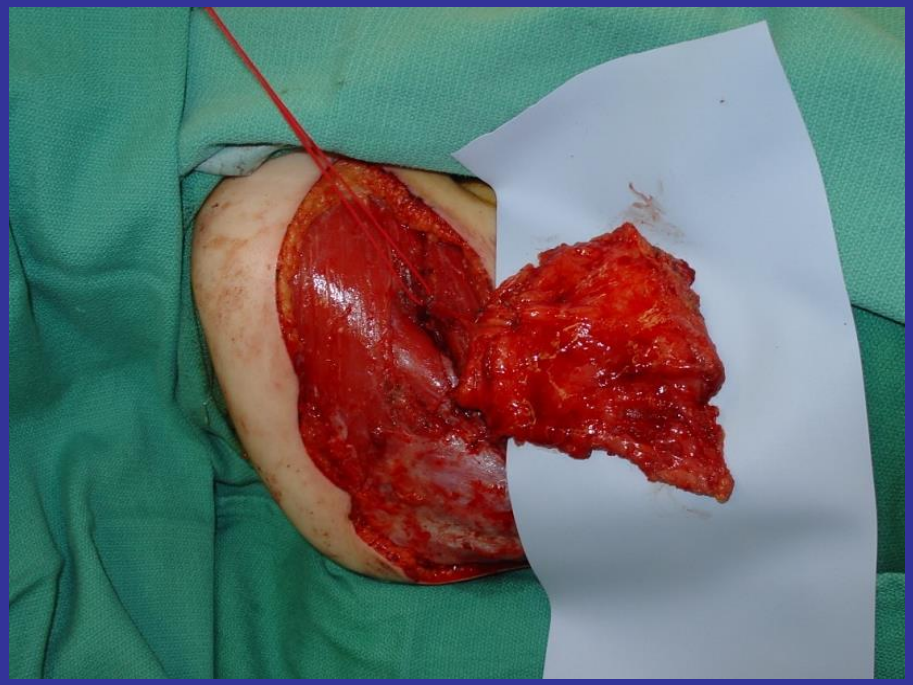


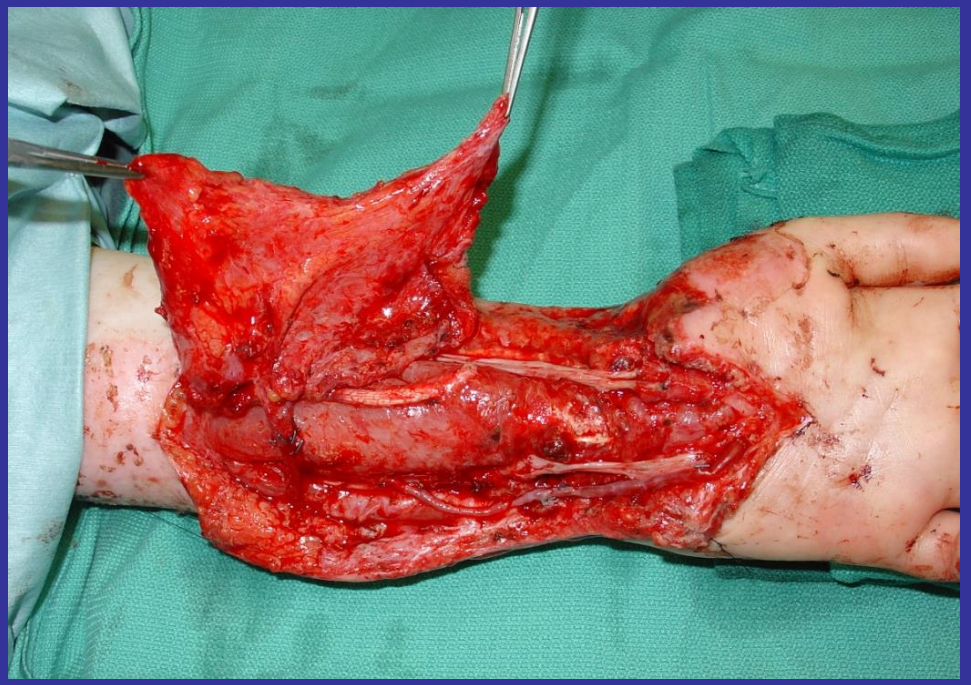
9 y/o male, motor vehicle accident






















VERSAJET



30 female, sustained motor vehicle accident















14 y/o boy, sustained motor vehicle accident









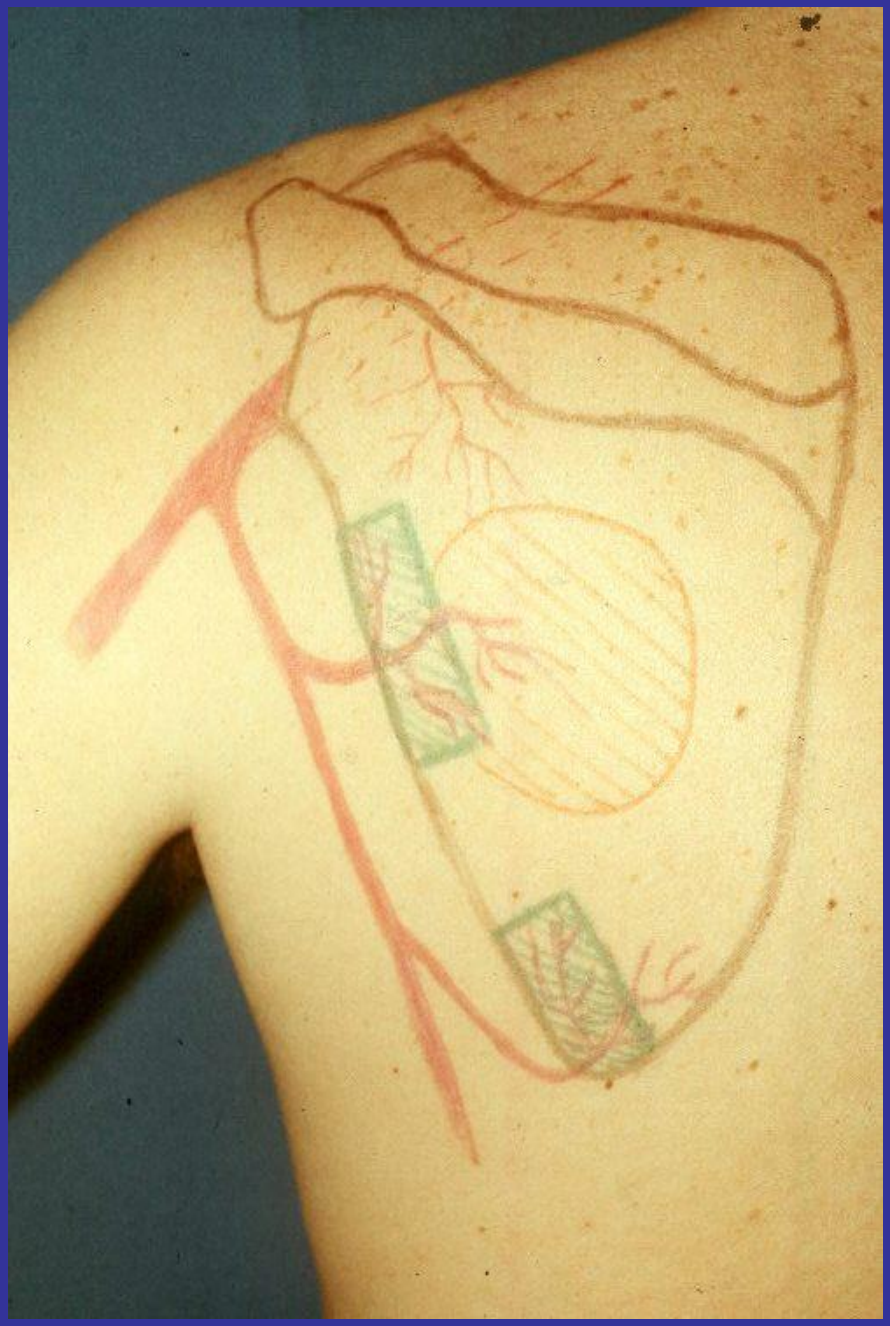
27 male, crushing injury at work

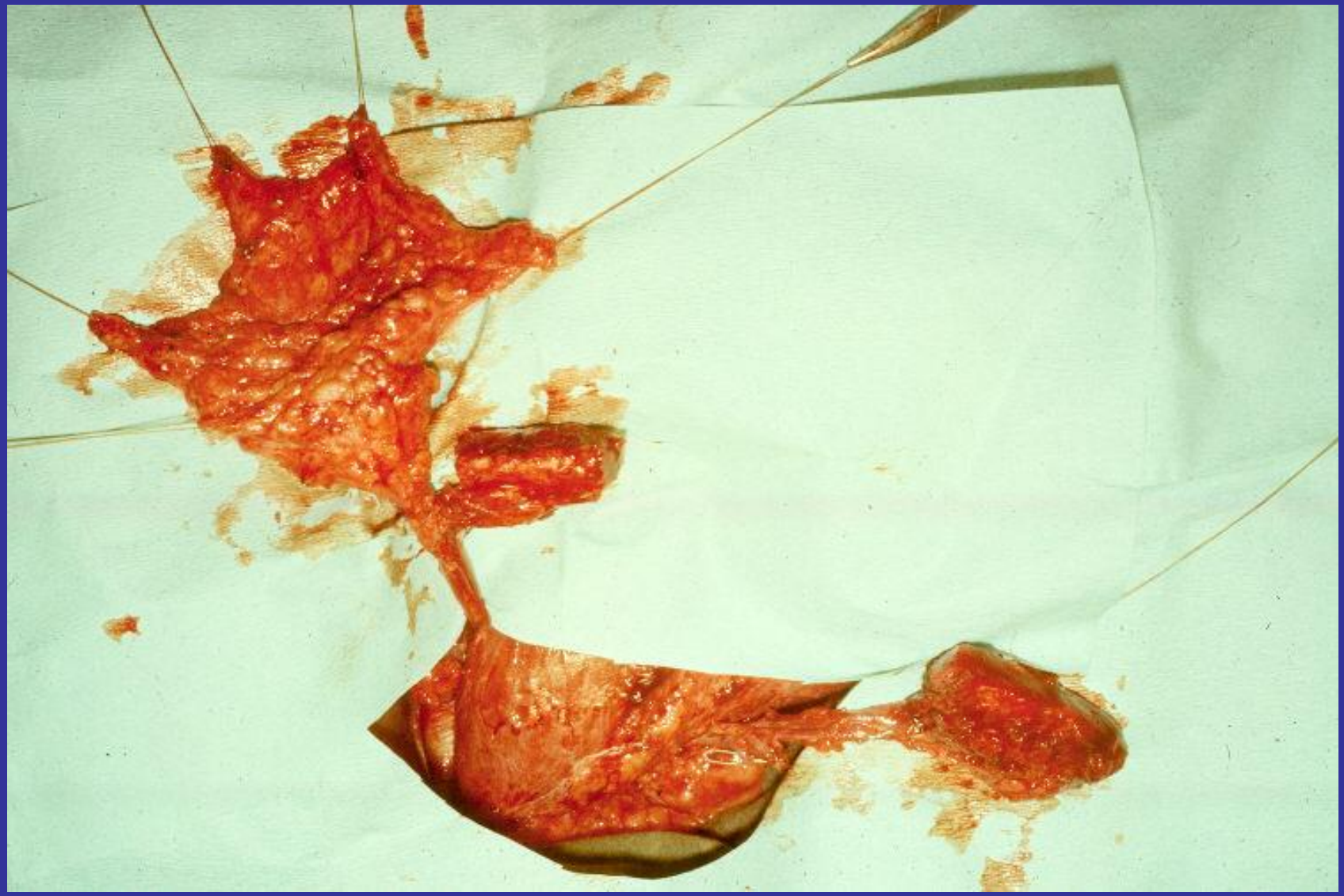


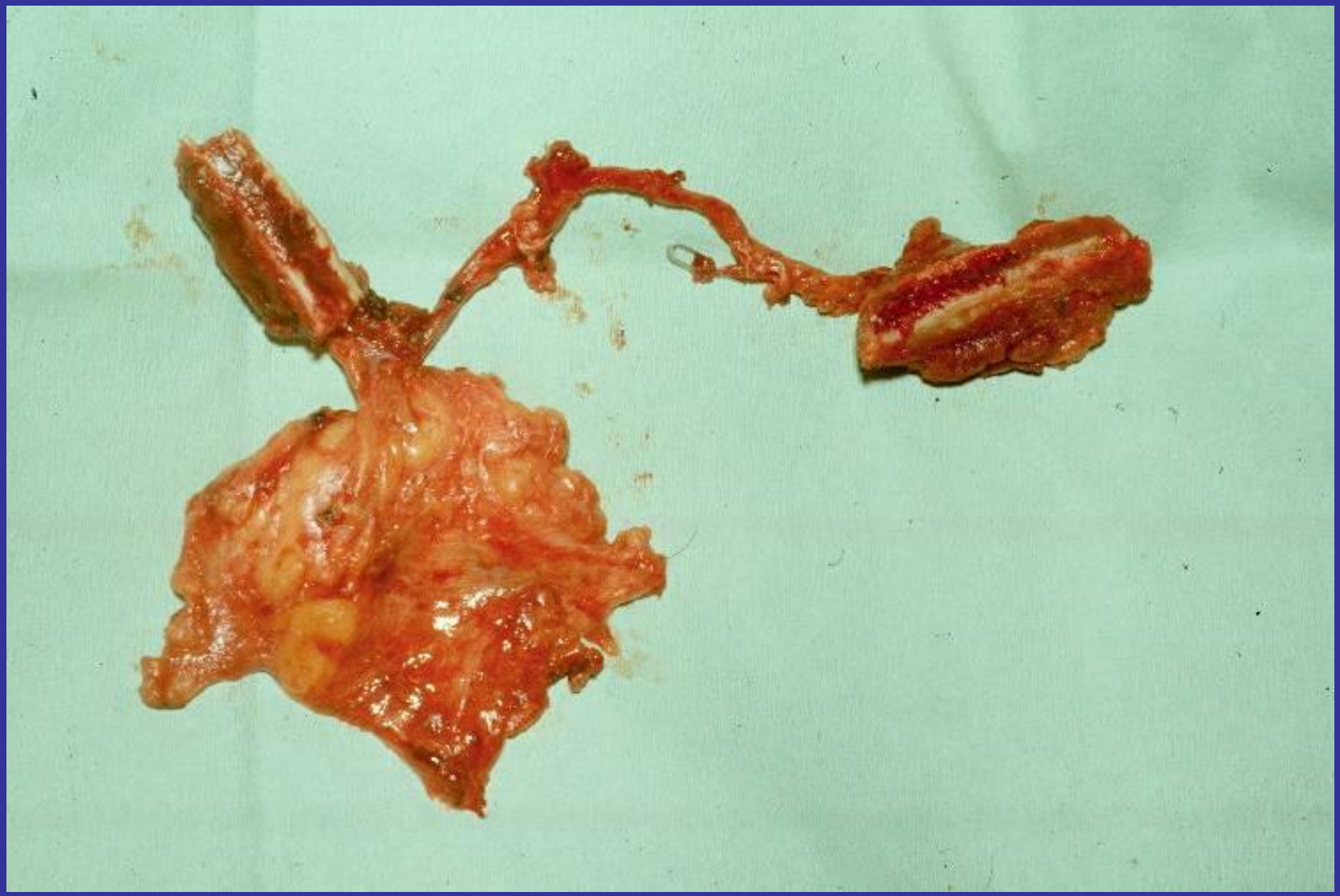


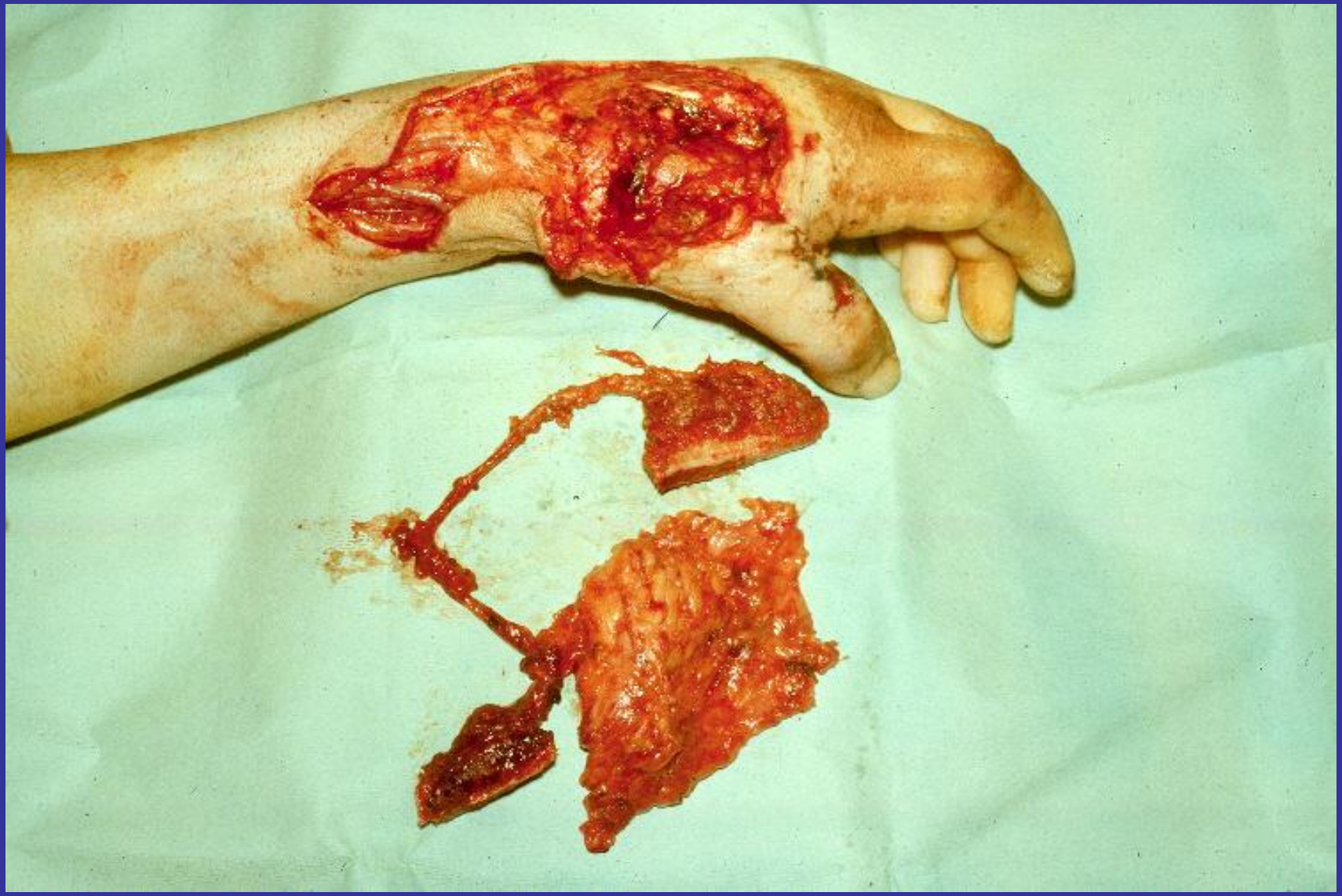


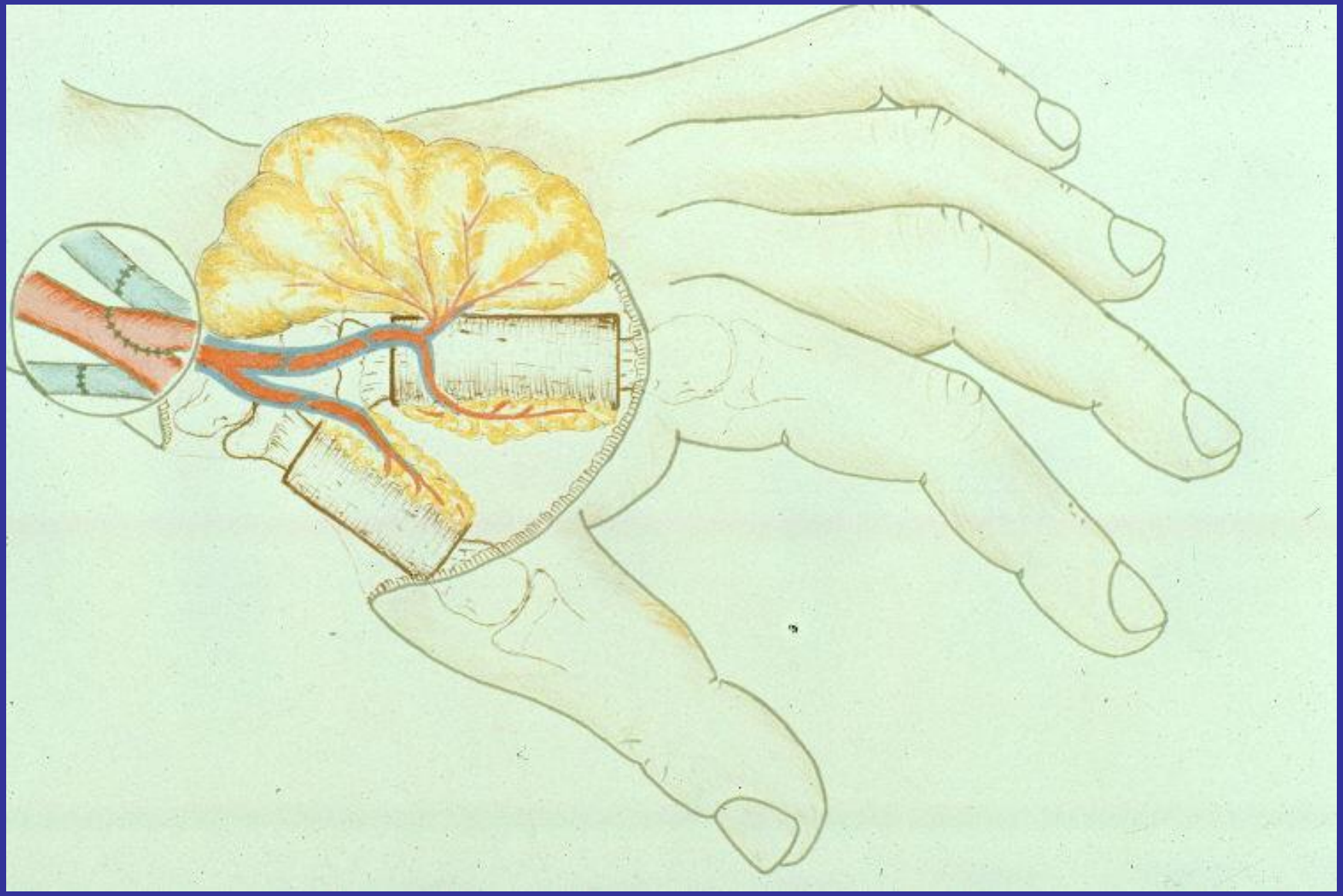


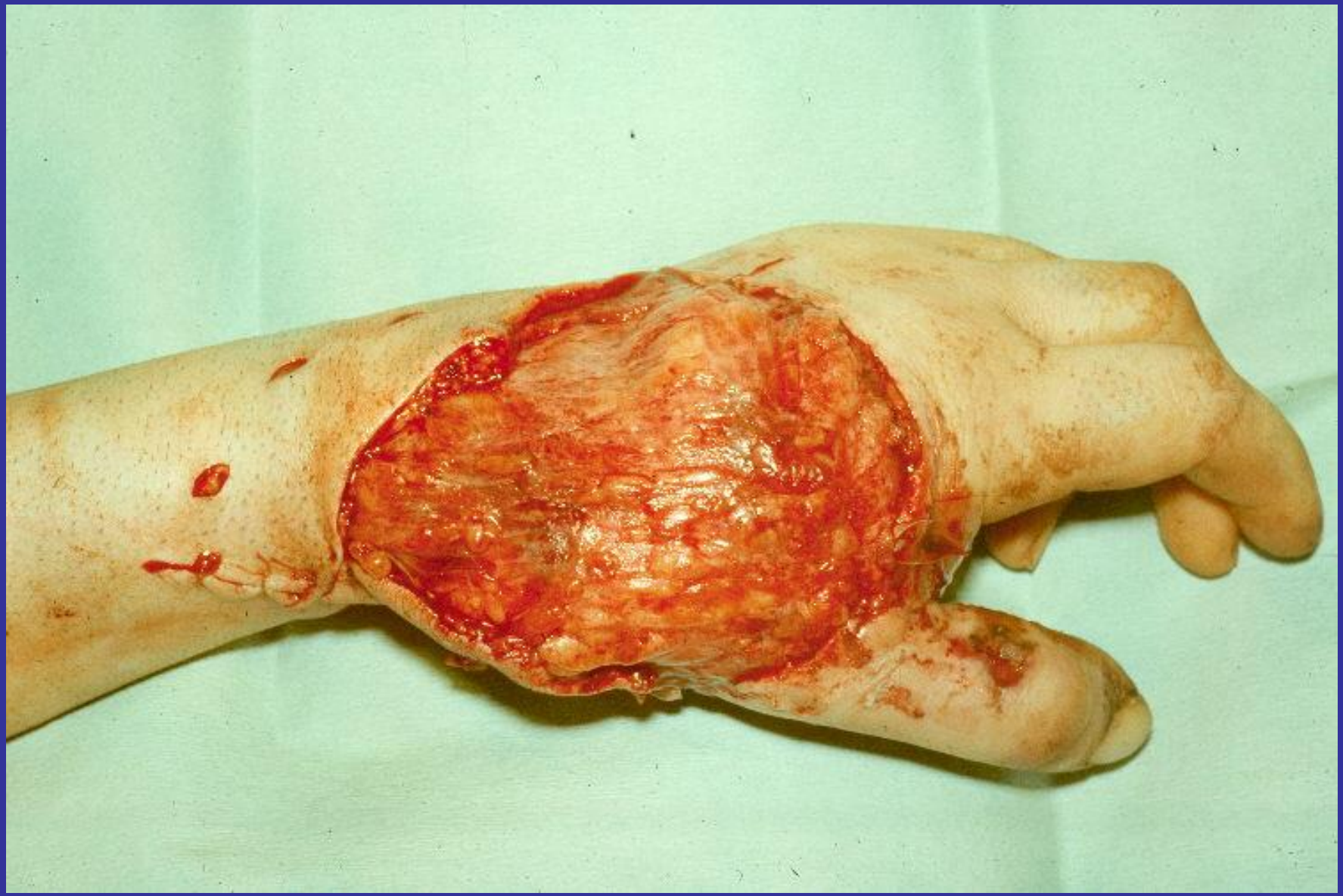



















OMMAND: POST OPERATION_







