American Society of Cosmetic Medicine & Surgery

# VIII Congresso Internacional de Cirurgia Plástica Estética

30 e 31 de Outubro 2016
Orlando, FL. USA.

# Rinoplastia em **20 Minutos**

Dr. Wagner de Moraes
(Rio de Janeiro, Brasil)

Dr. Wagner de Moraes
e
Dr. George Peck

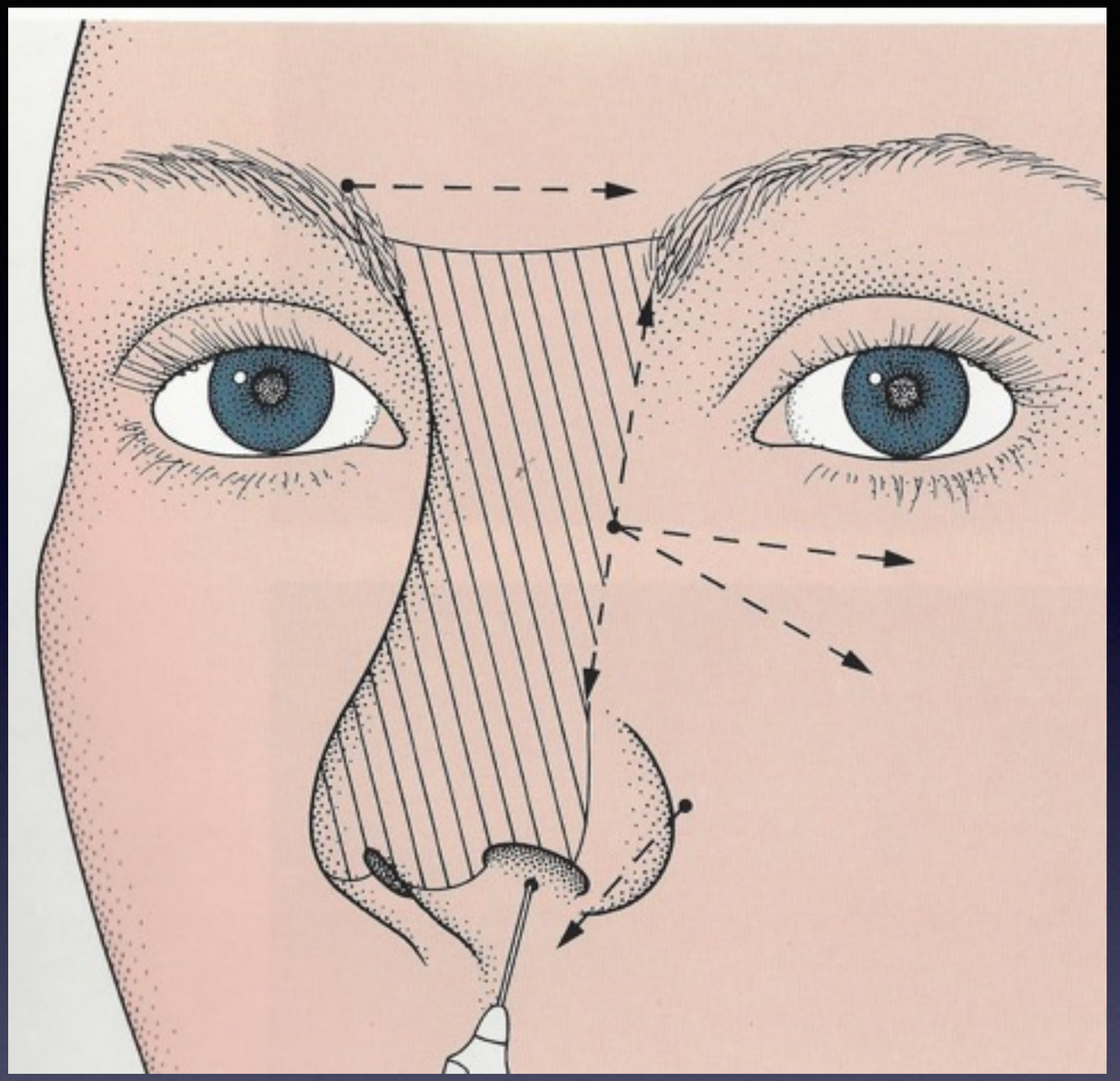
New Jersey, USA
1984



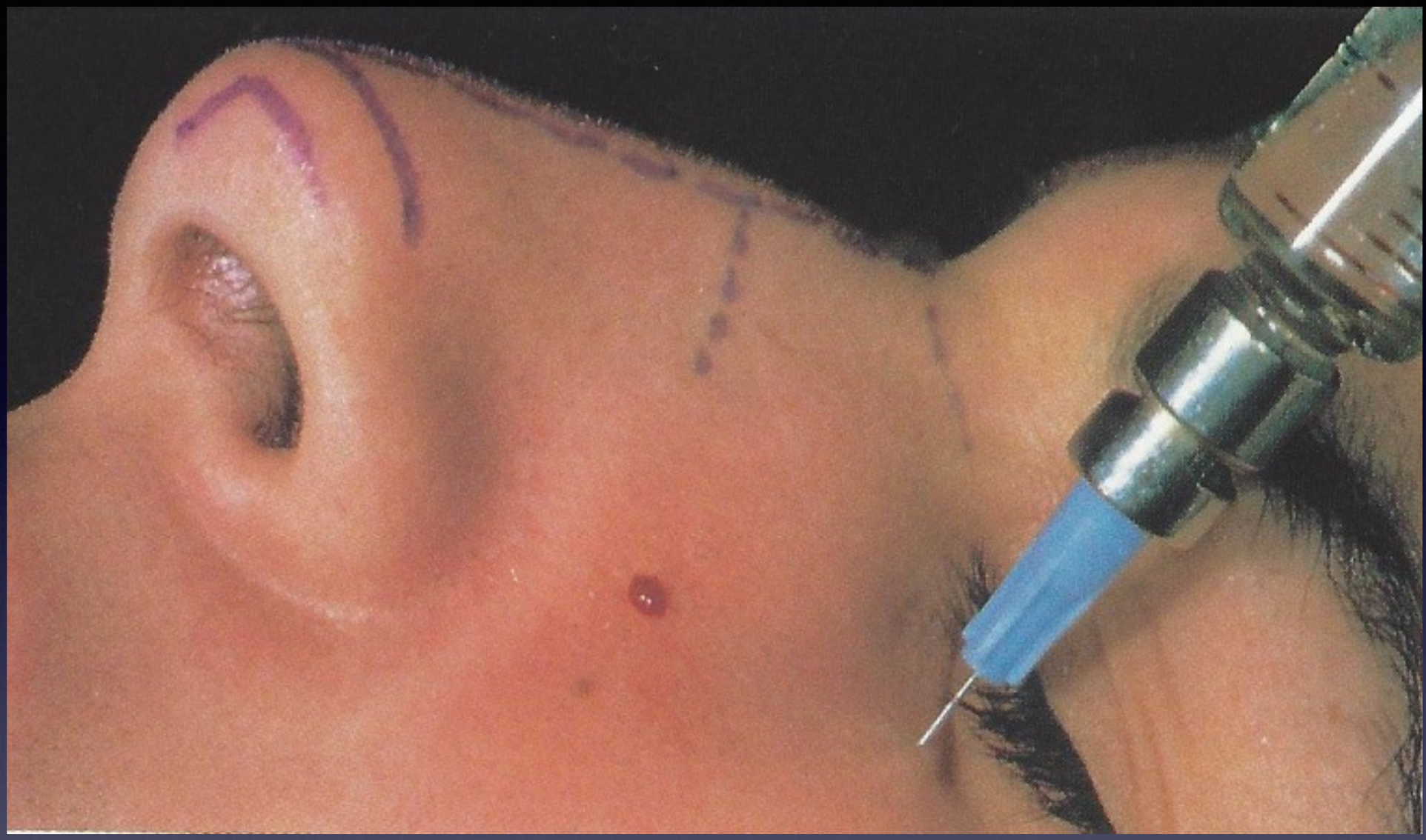
Dr. Wagner de Moraes
e
Dr. George Peck

New York, USA
1995

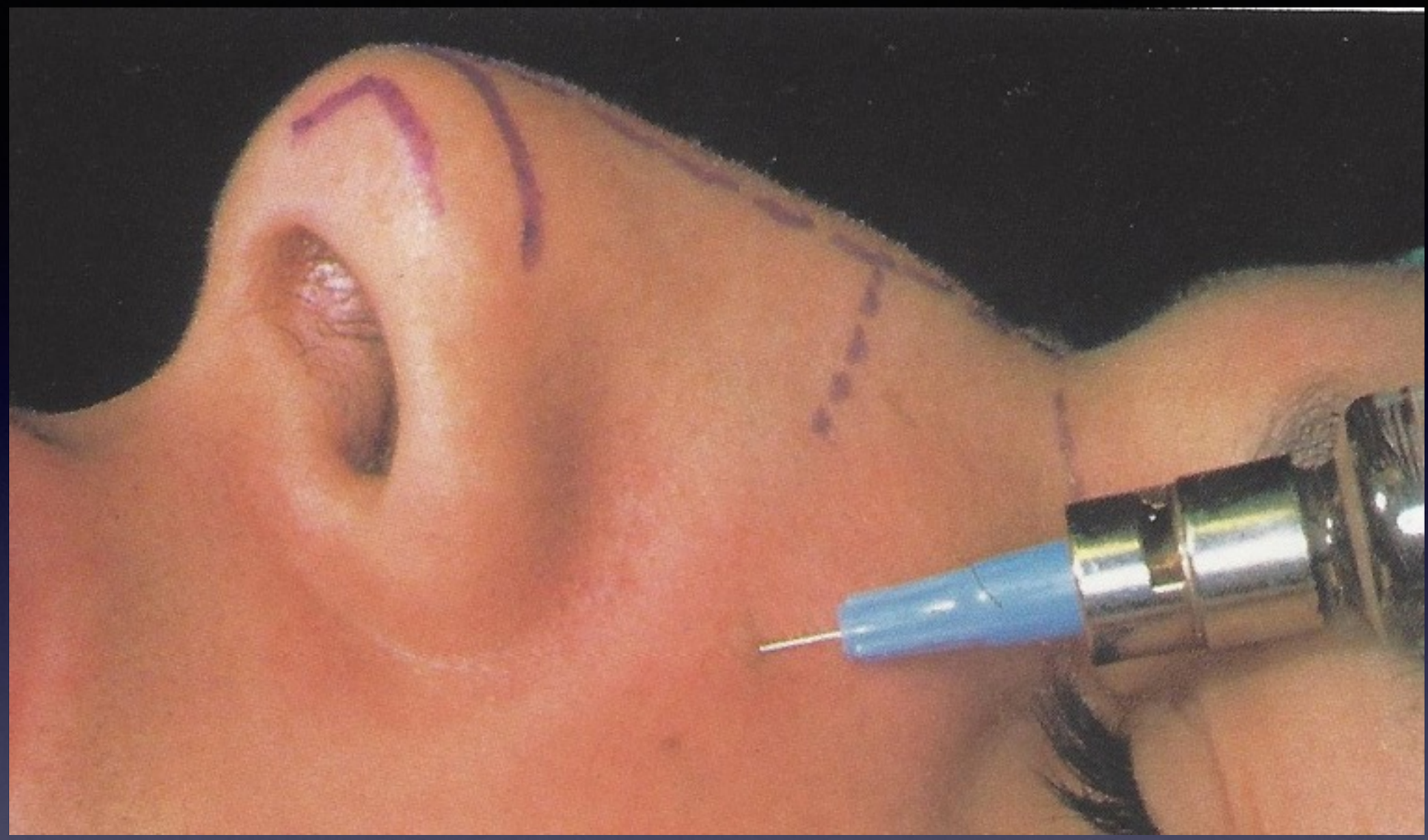




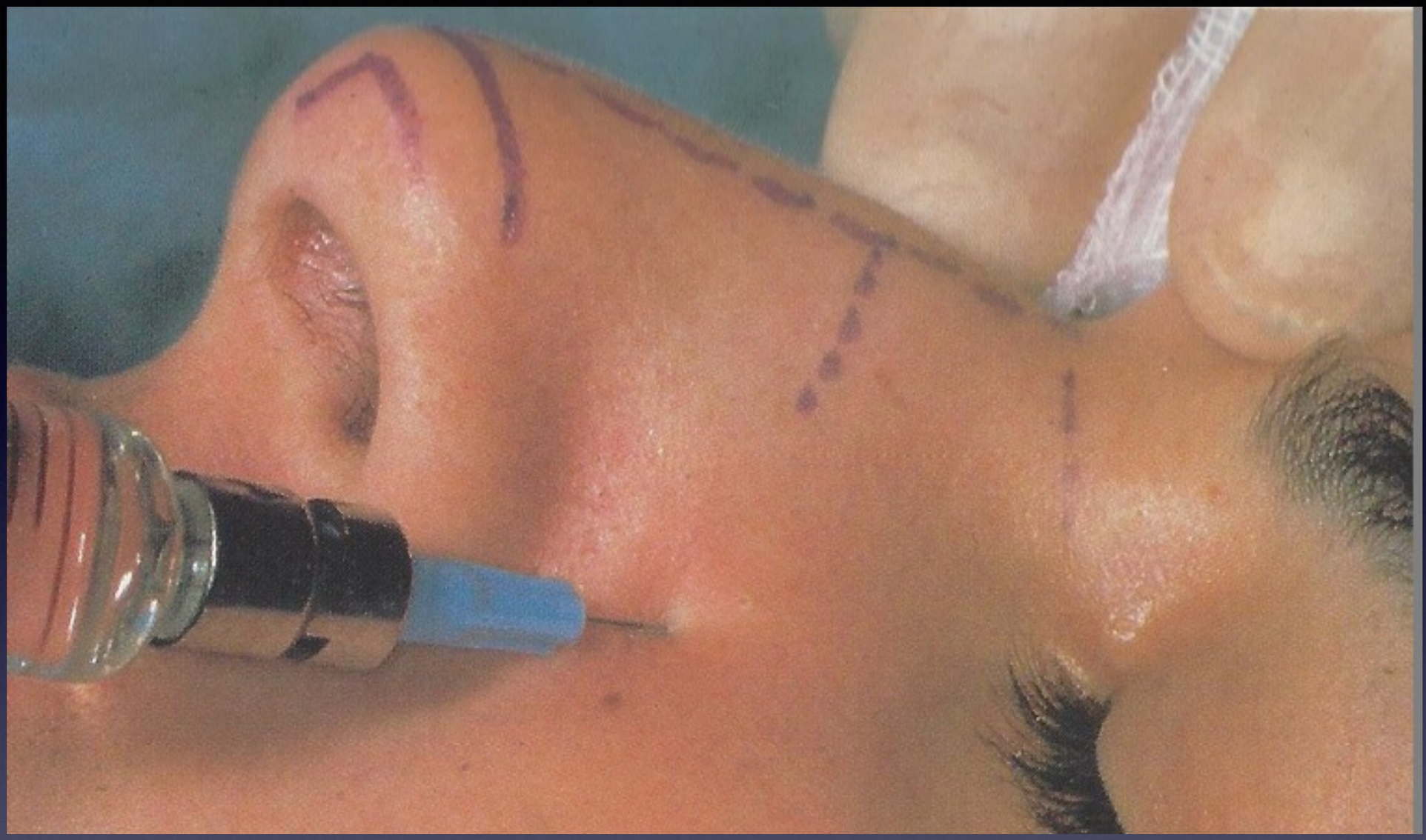
# Anesthesia



# Anesthesia



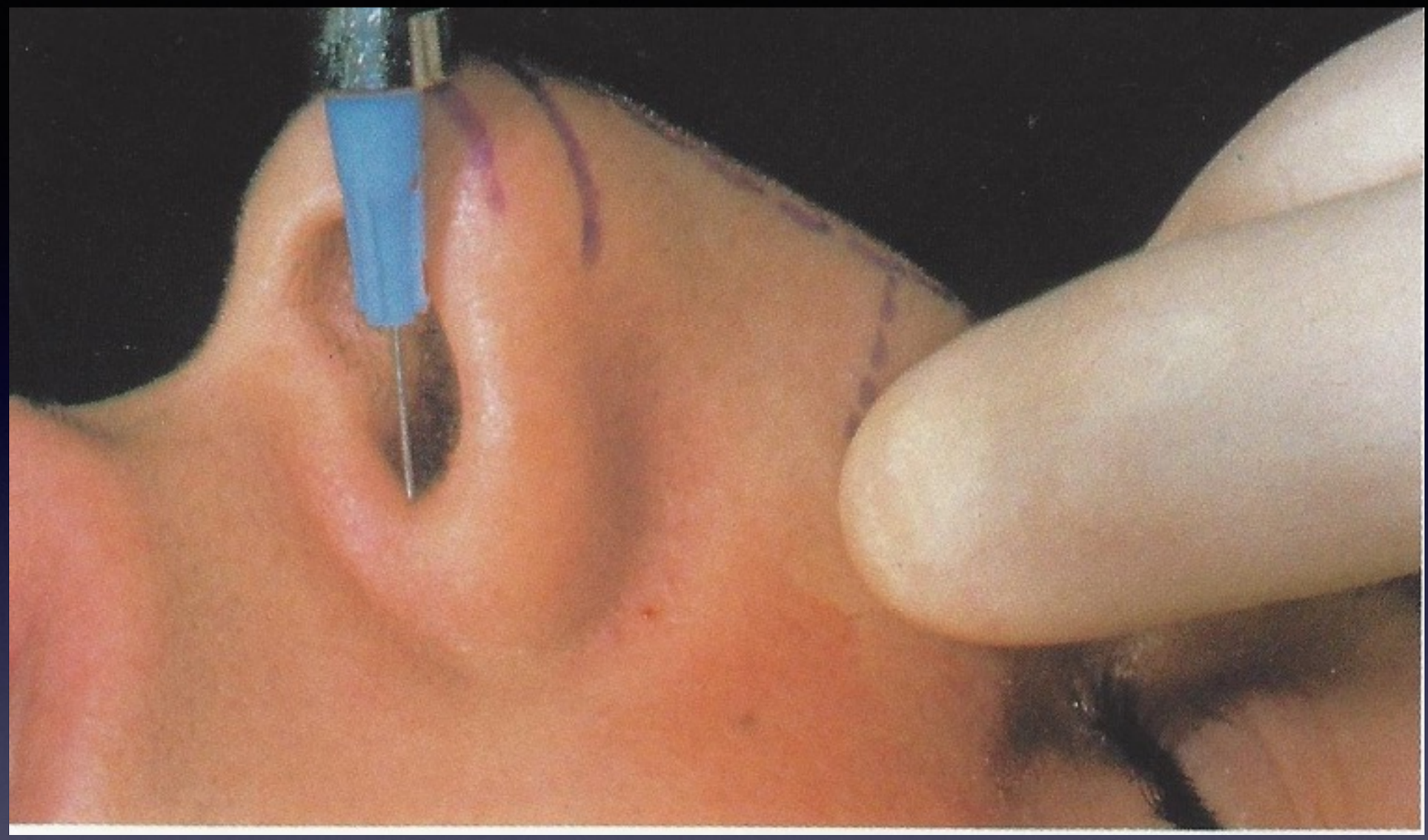
# Anesthesia



# Anesthesia



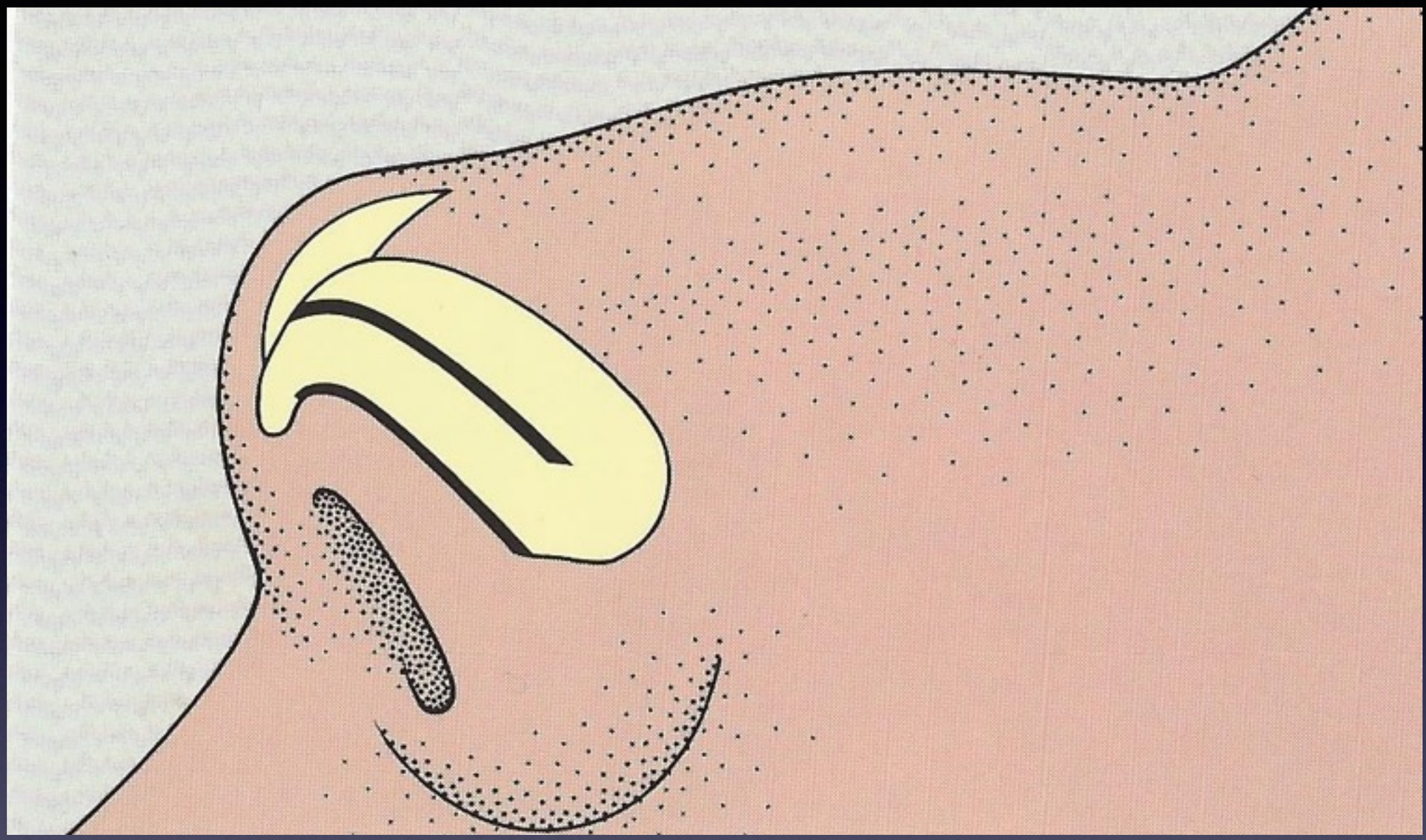
# Anesthesia



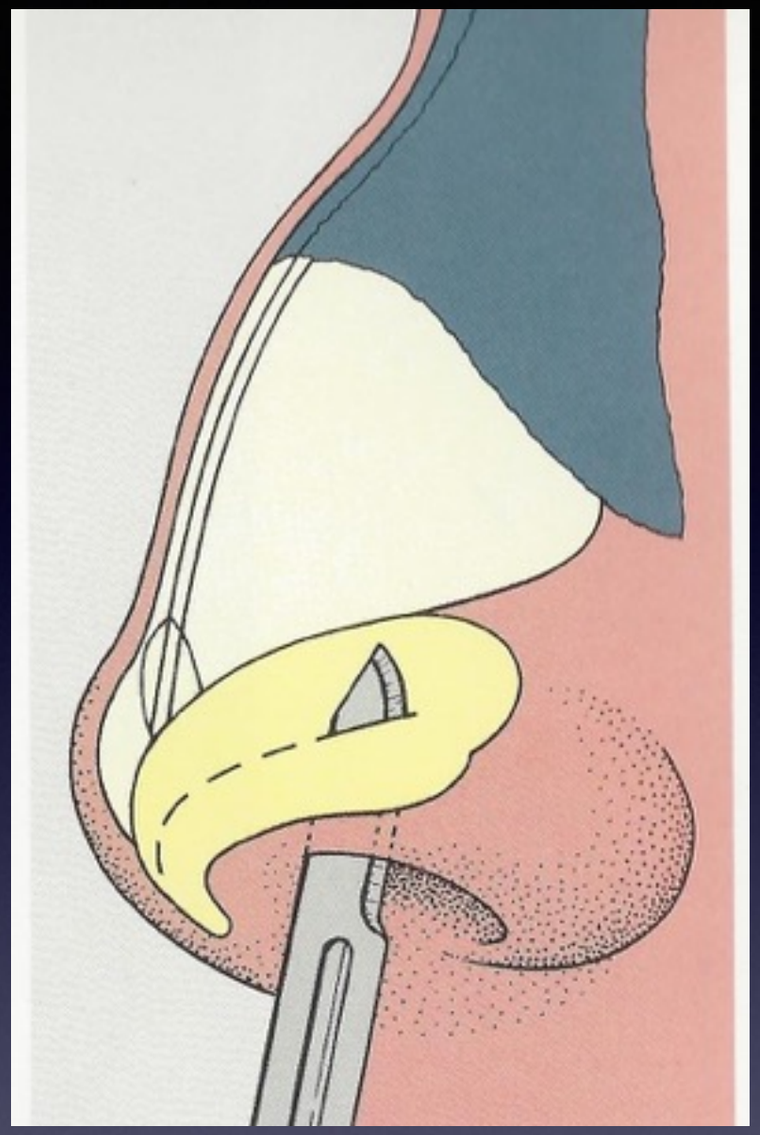
# Anesthesia



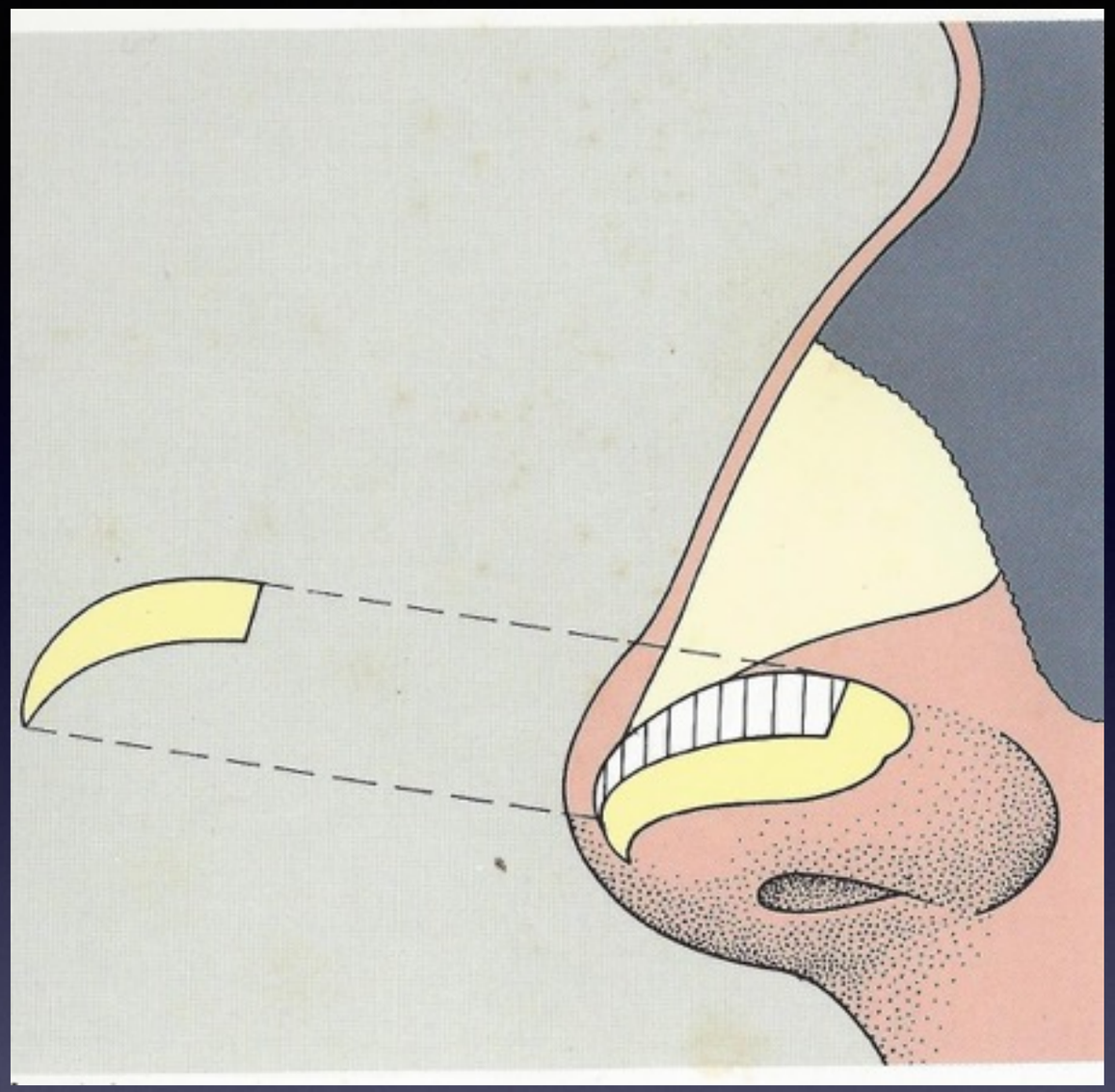
# Anesthesia



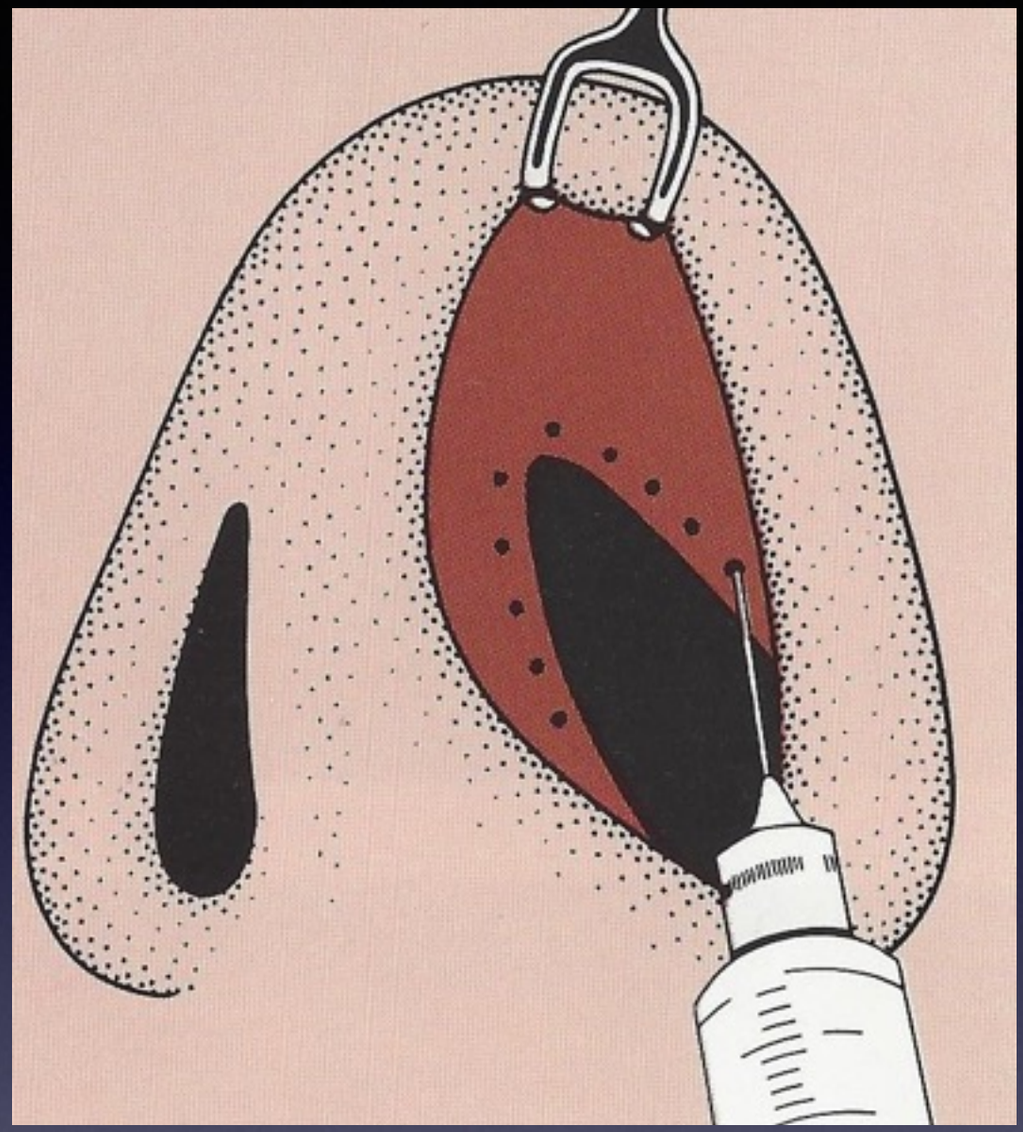
# Transected Lower Lateral Cartilage



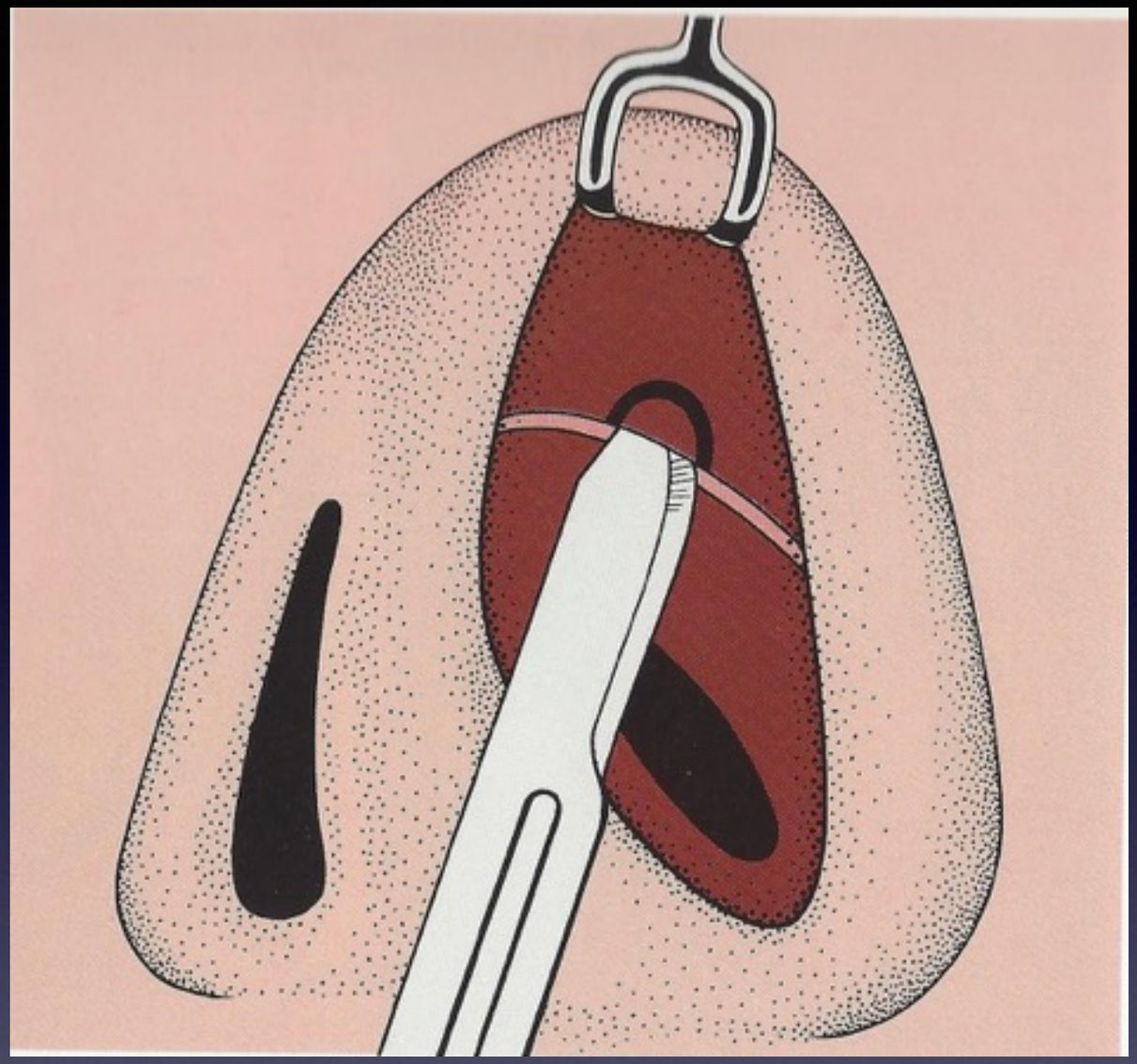
# Transected Lower Lateral Cartilage



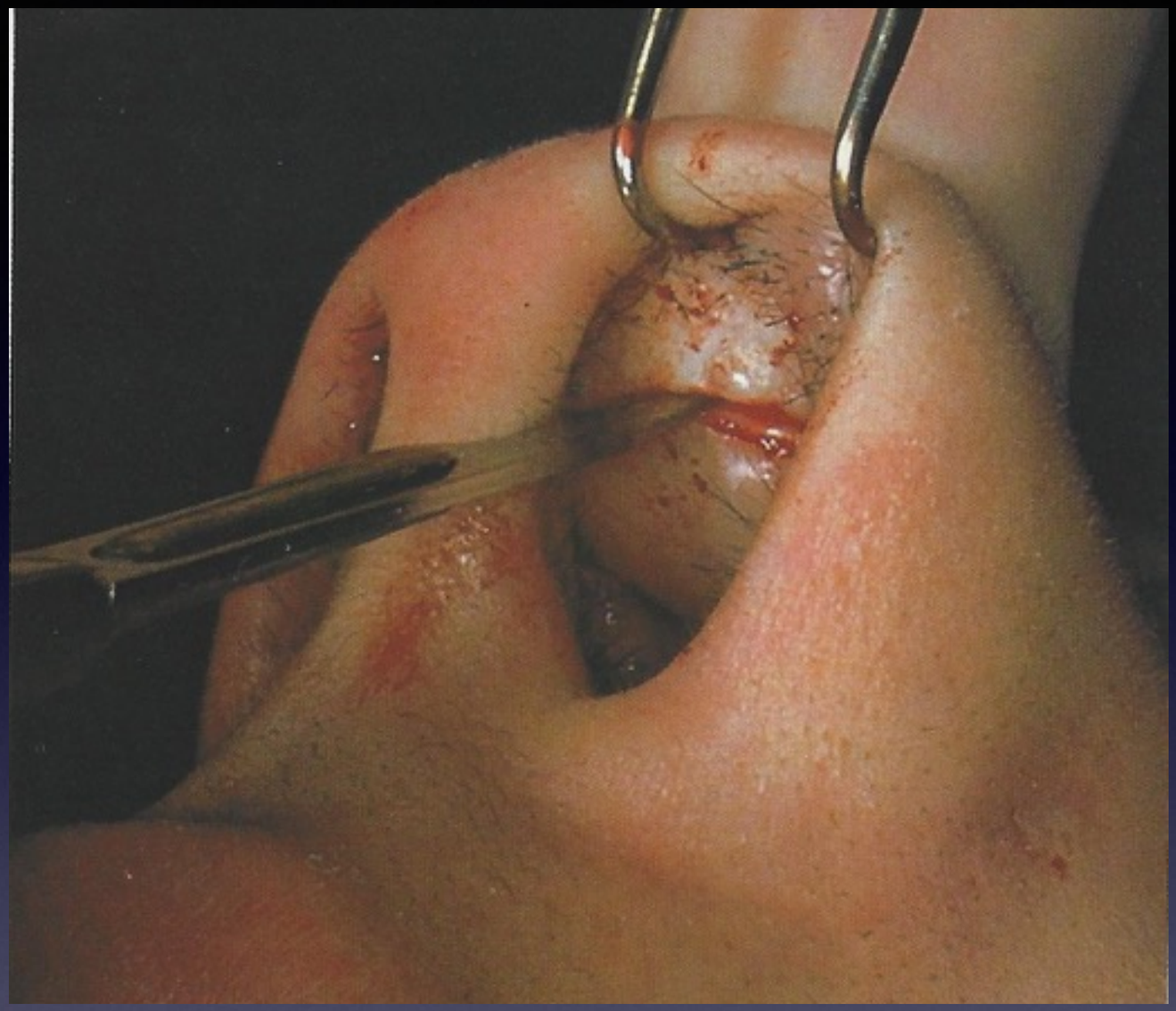
# Transected Lower Lateral Cartilage



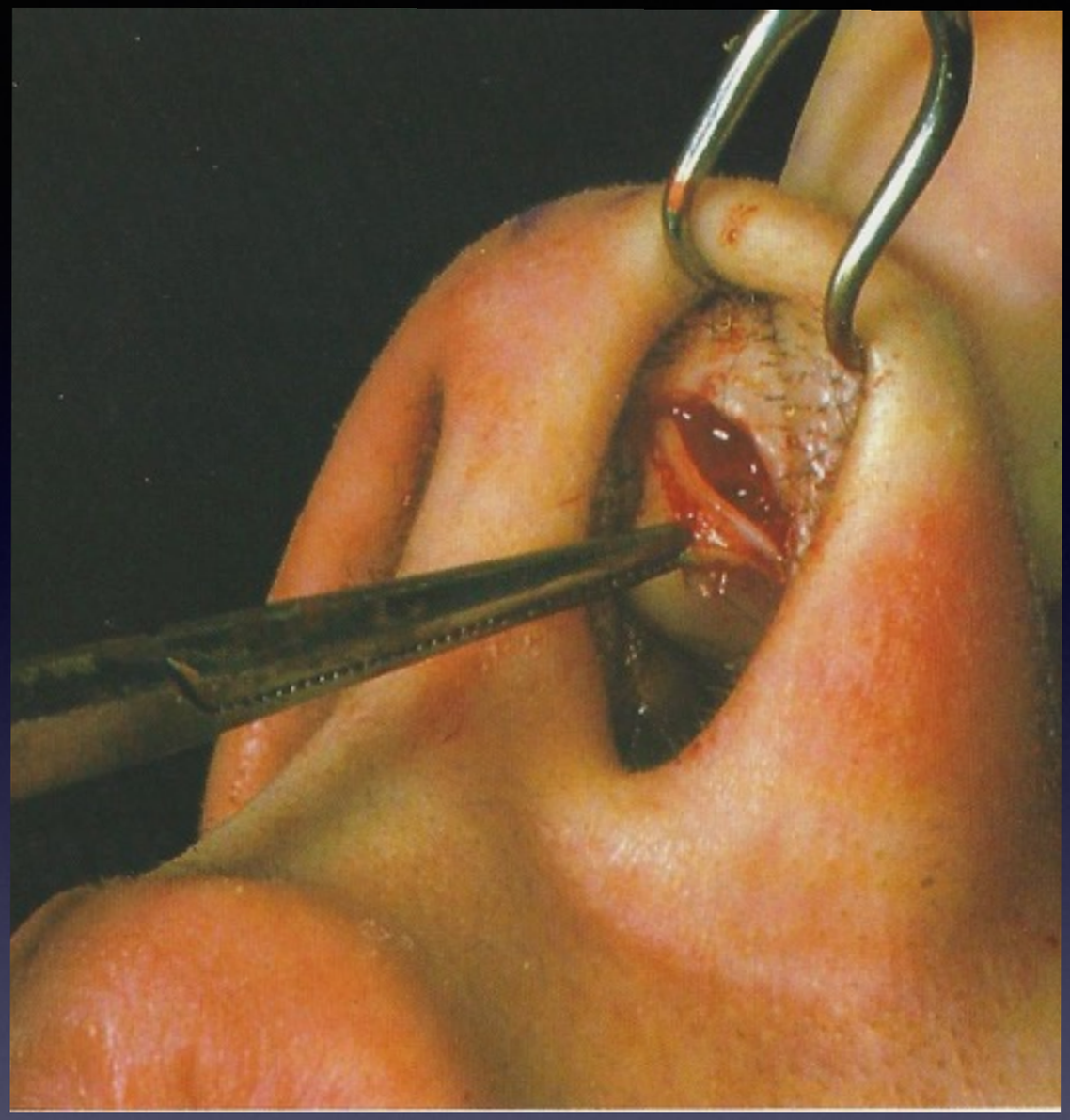
# Transected Lower Lateral Cartilage



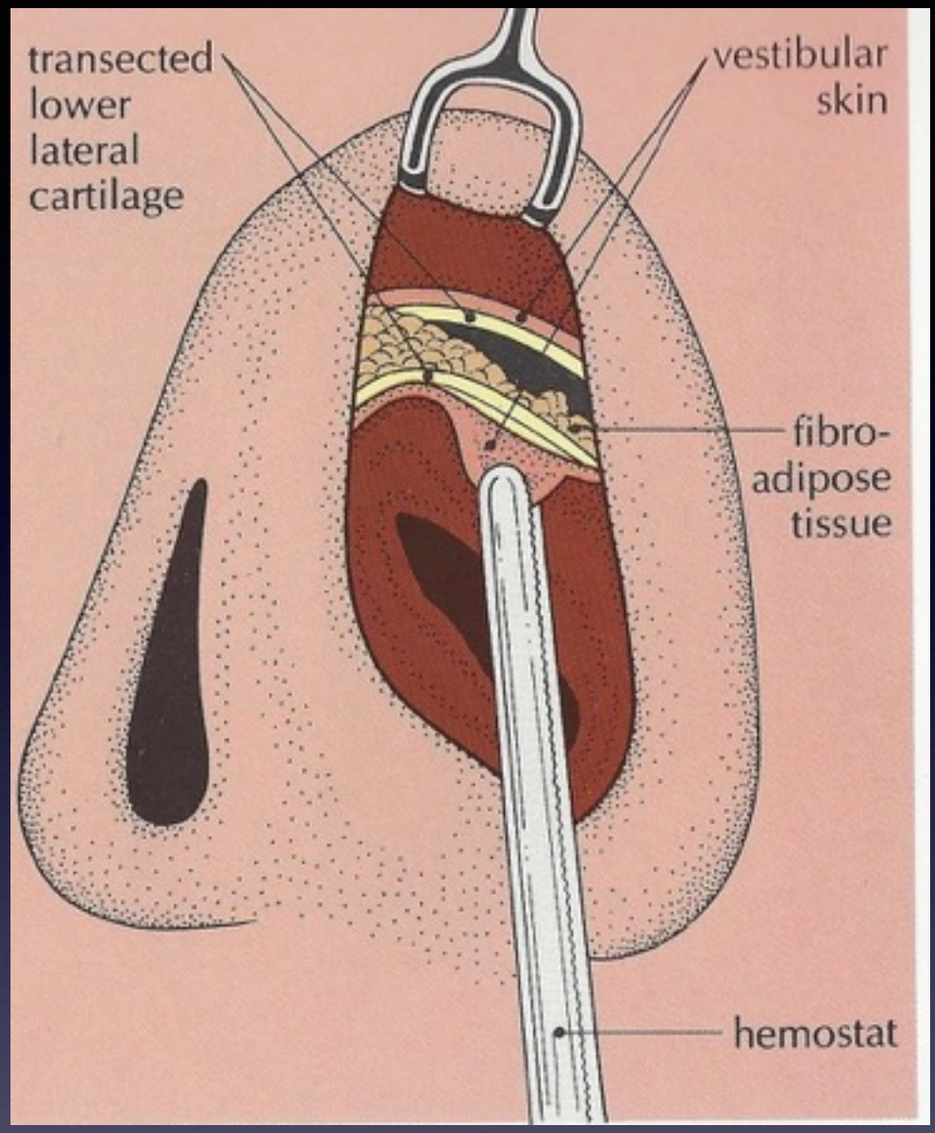
# Transected Lower Lateral Cartilage



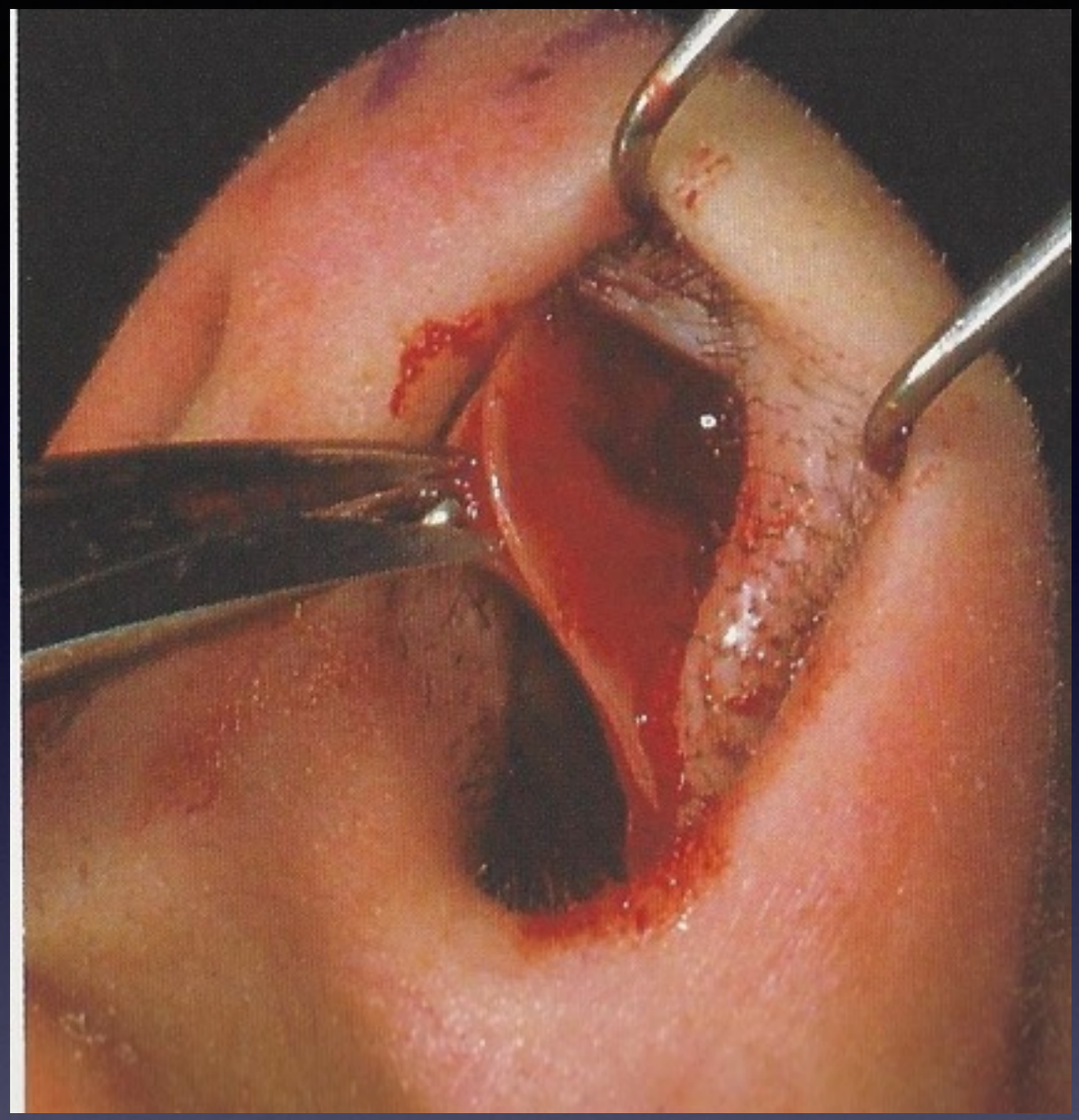
# Transected Lower Lateral Cartilage



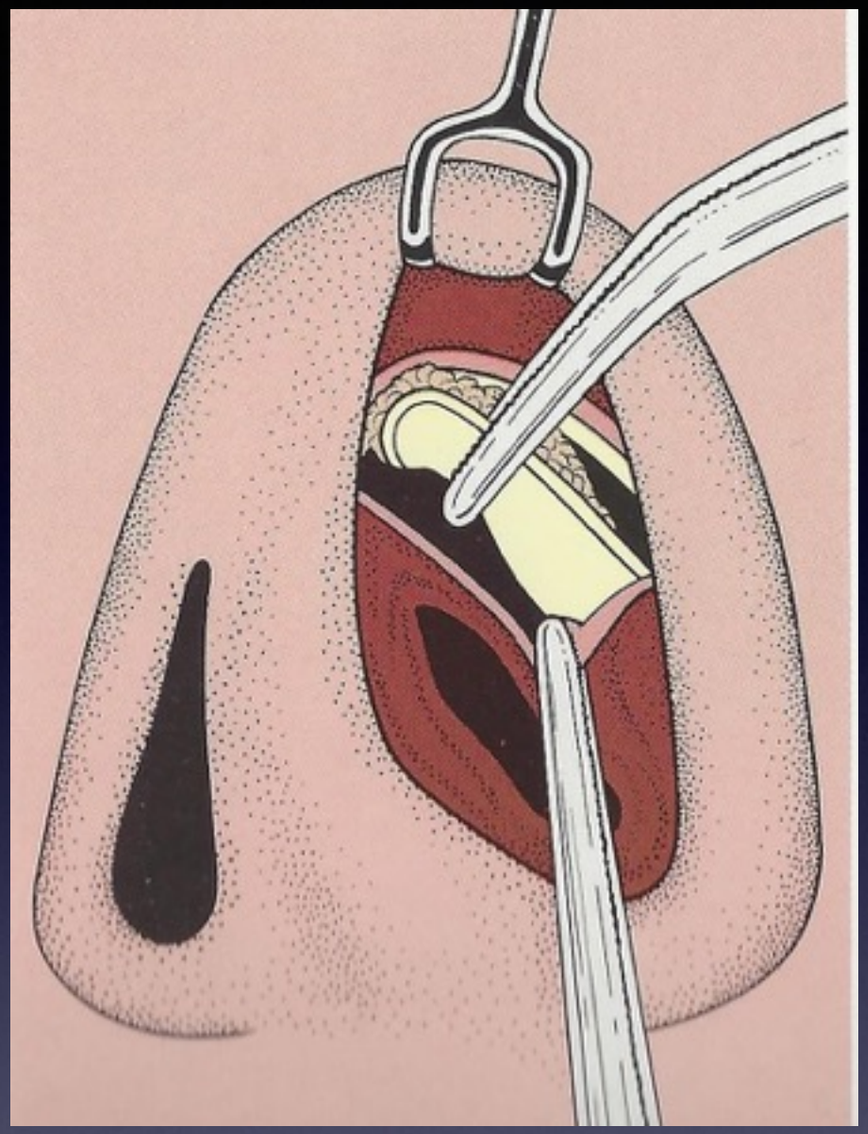
# Transected Lower Lateral Cartilage



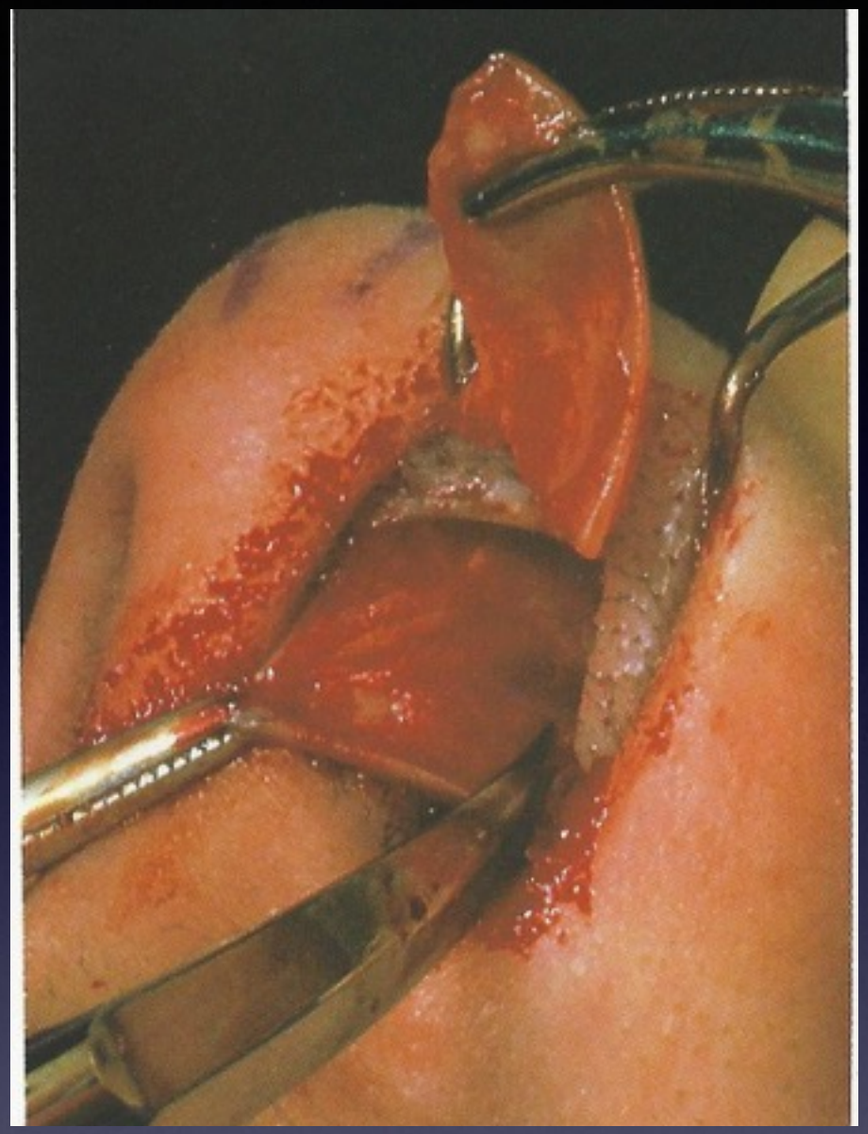

# Transected Lower Lateral Cartilage



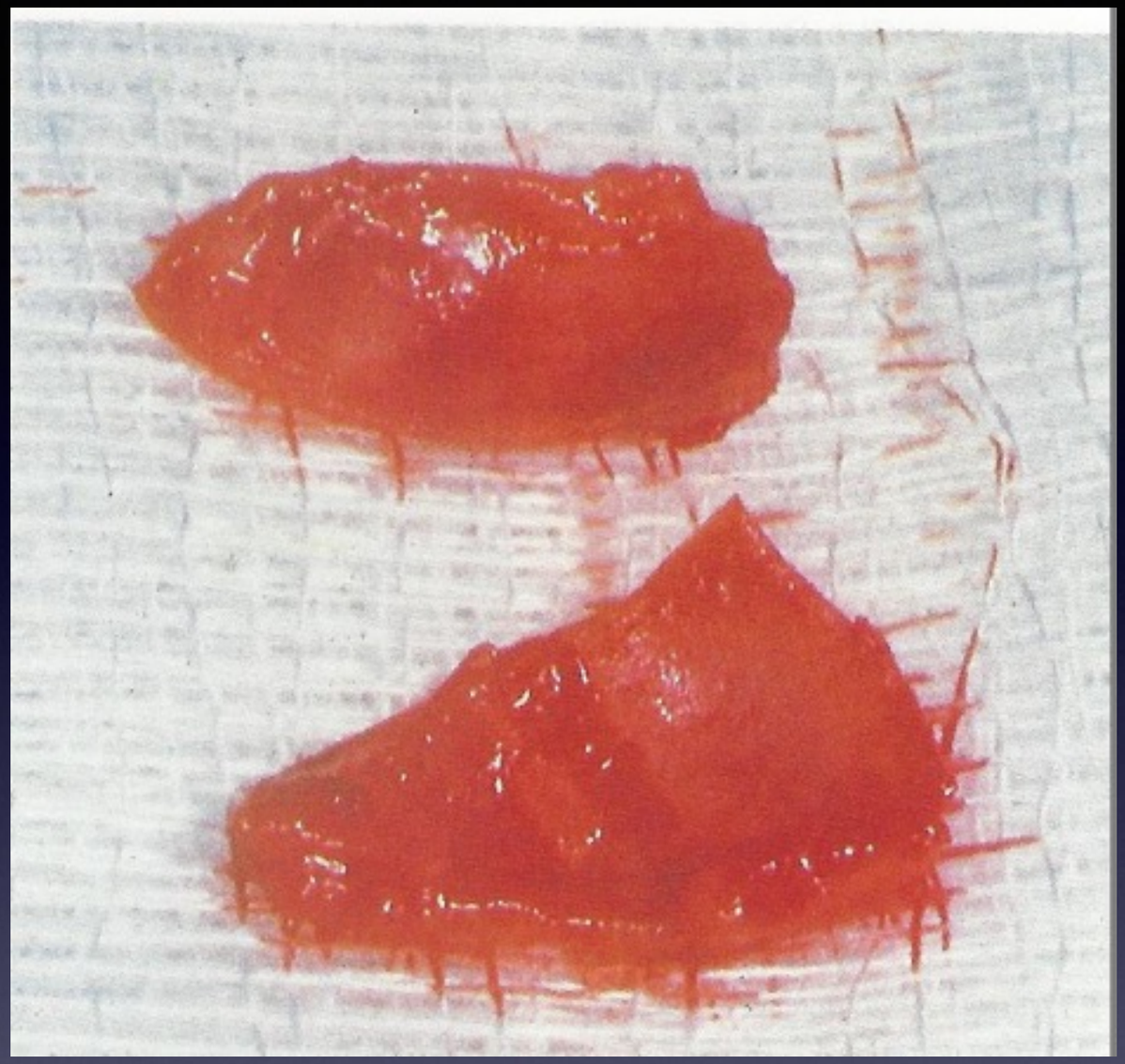
# Transected Lower Lateral Cartilage



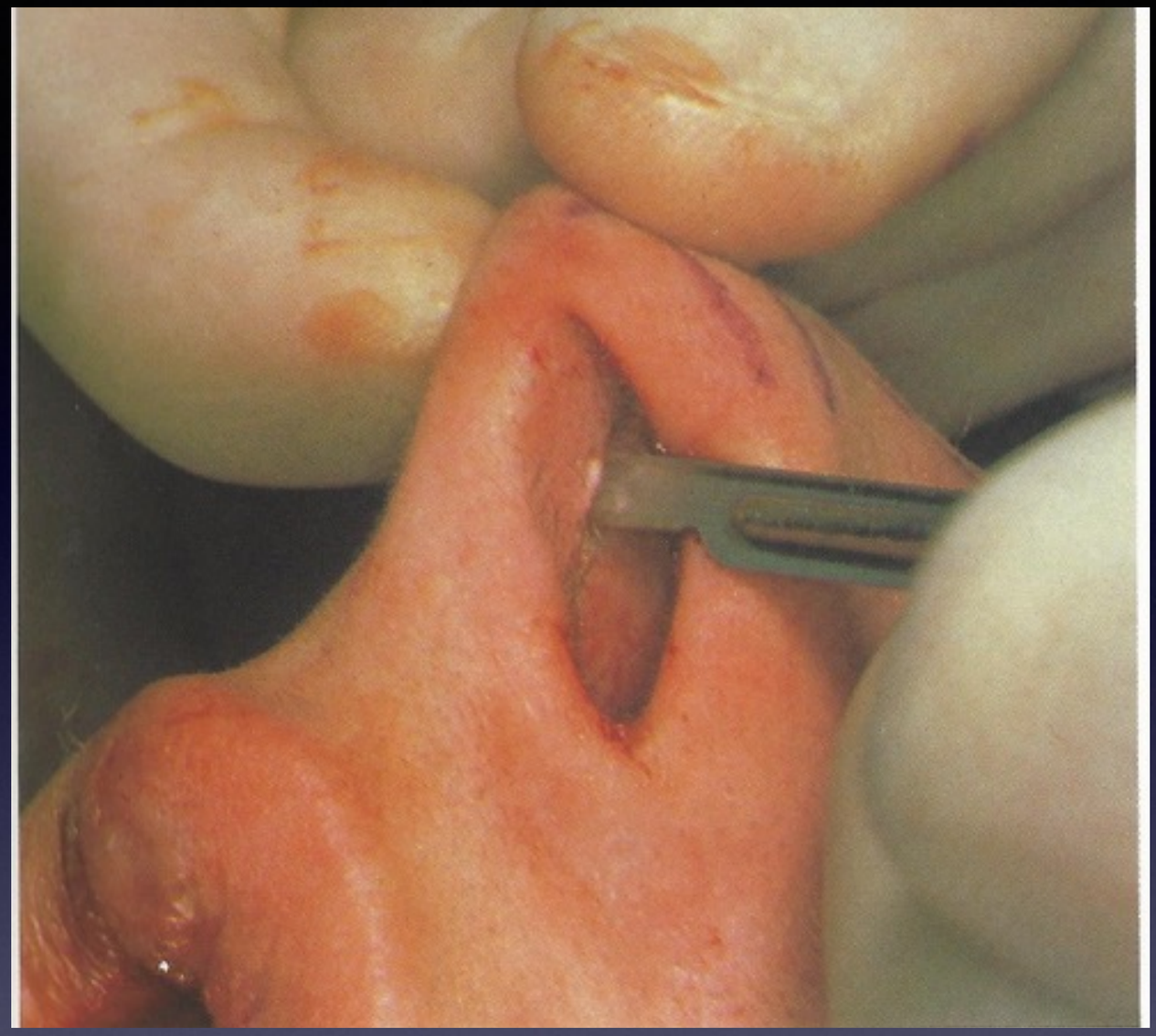
# Transected Lower Lateral Cartilage



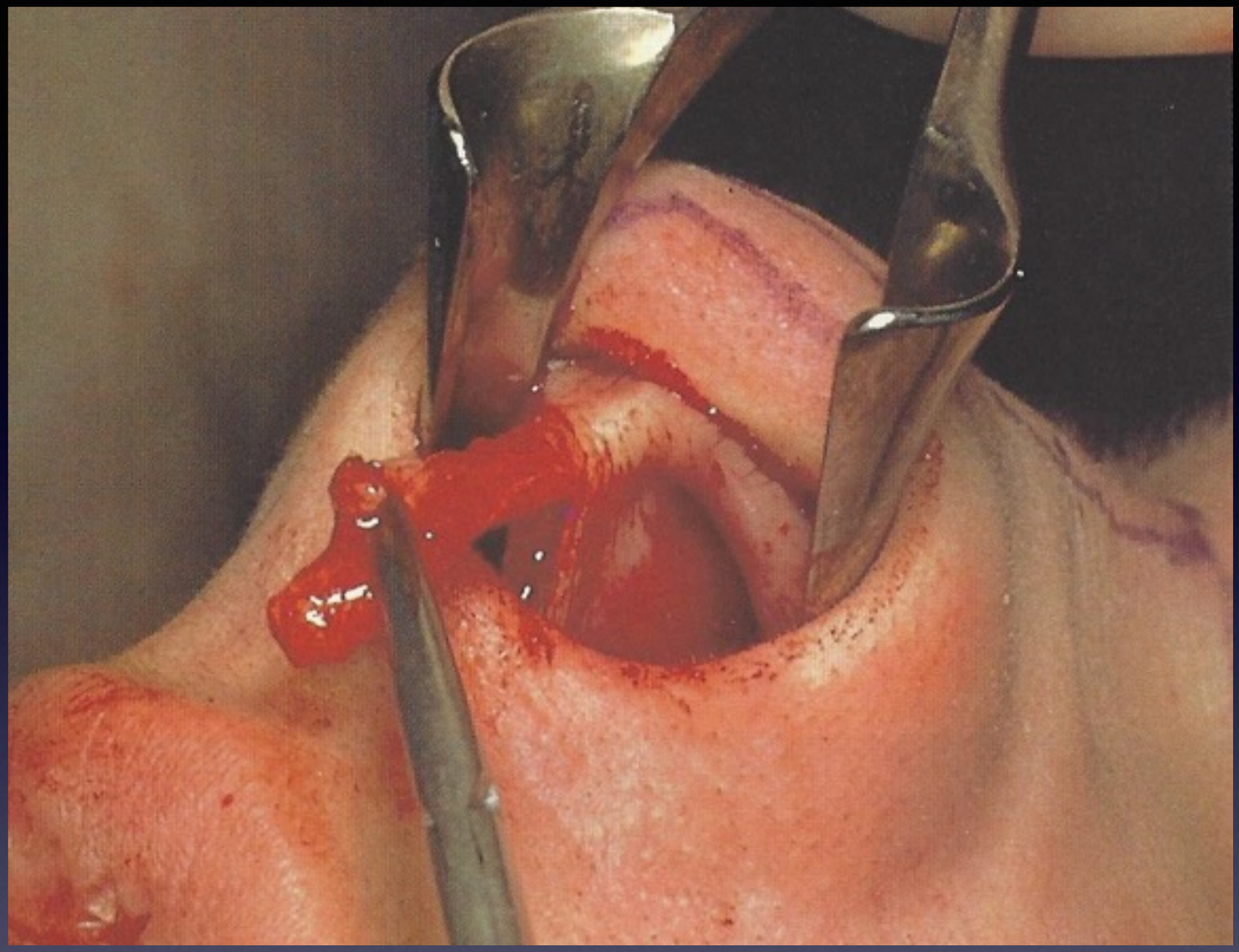
# Transected Lower Lateral Cartilage



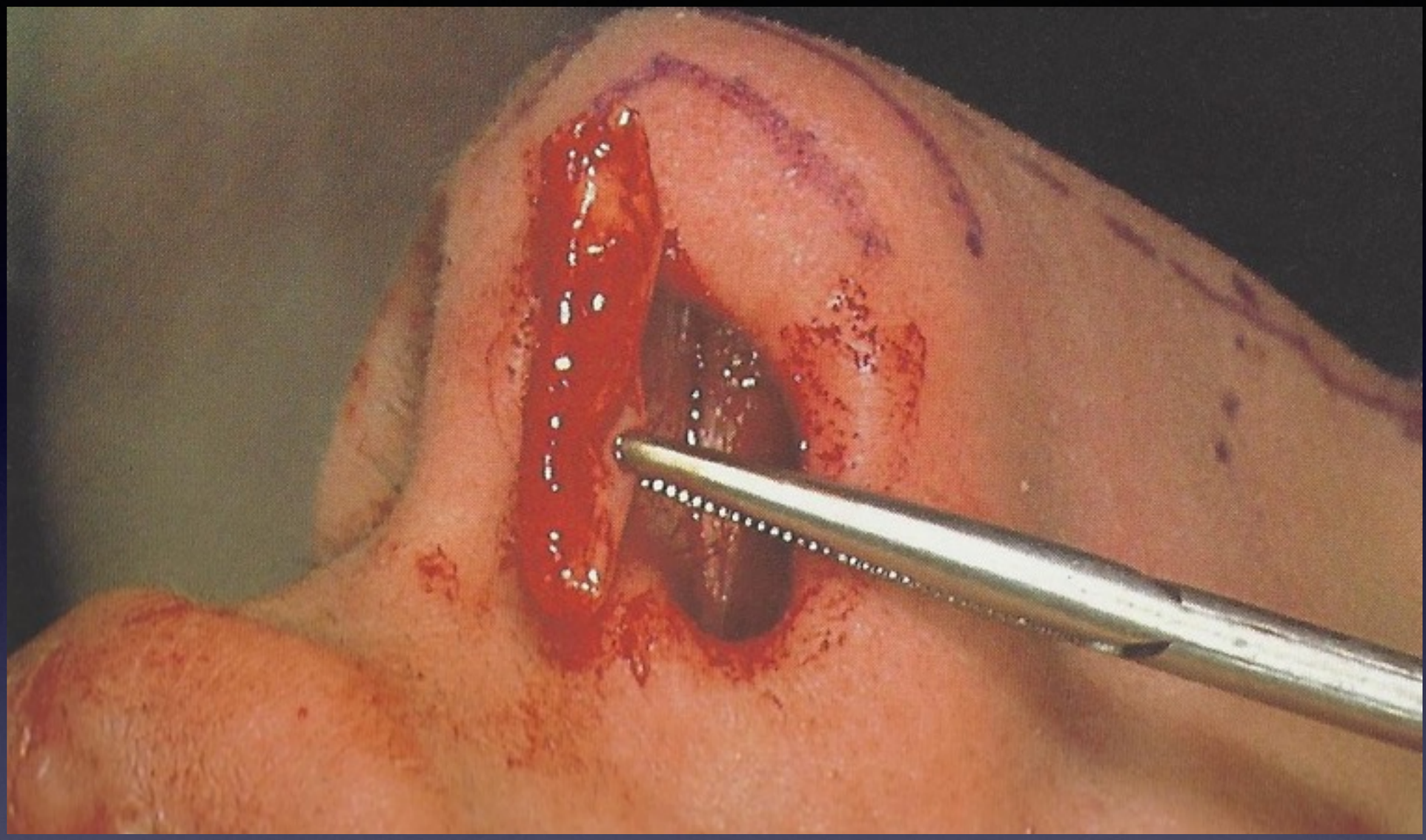
# Transected Lower Lateral Cartilage



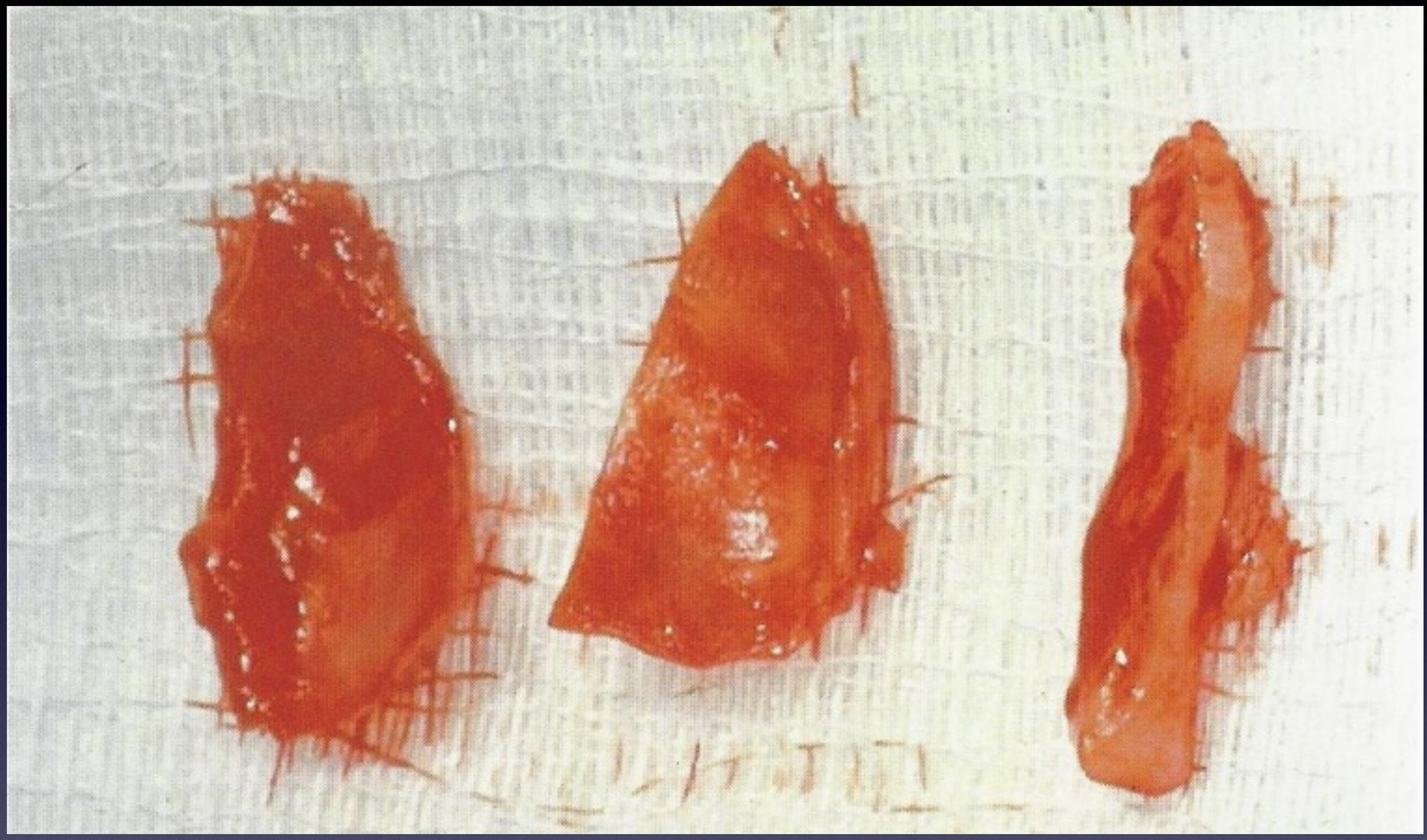
# Elevation of the Columella and/or Nasal Tip



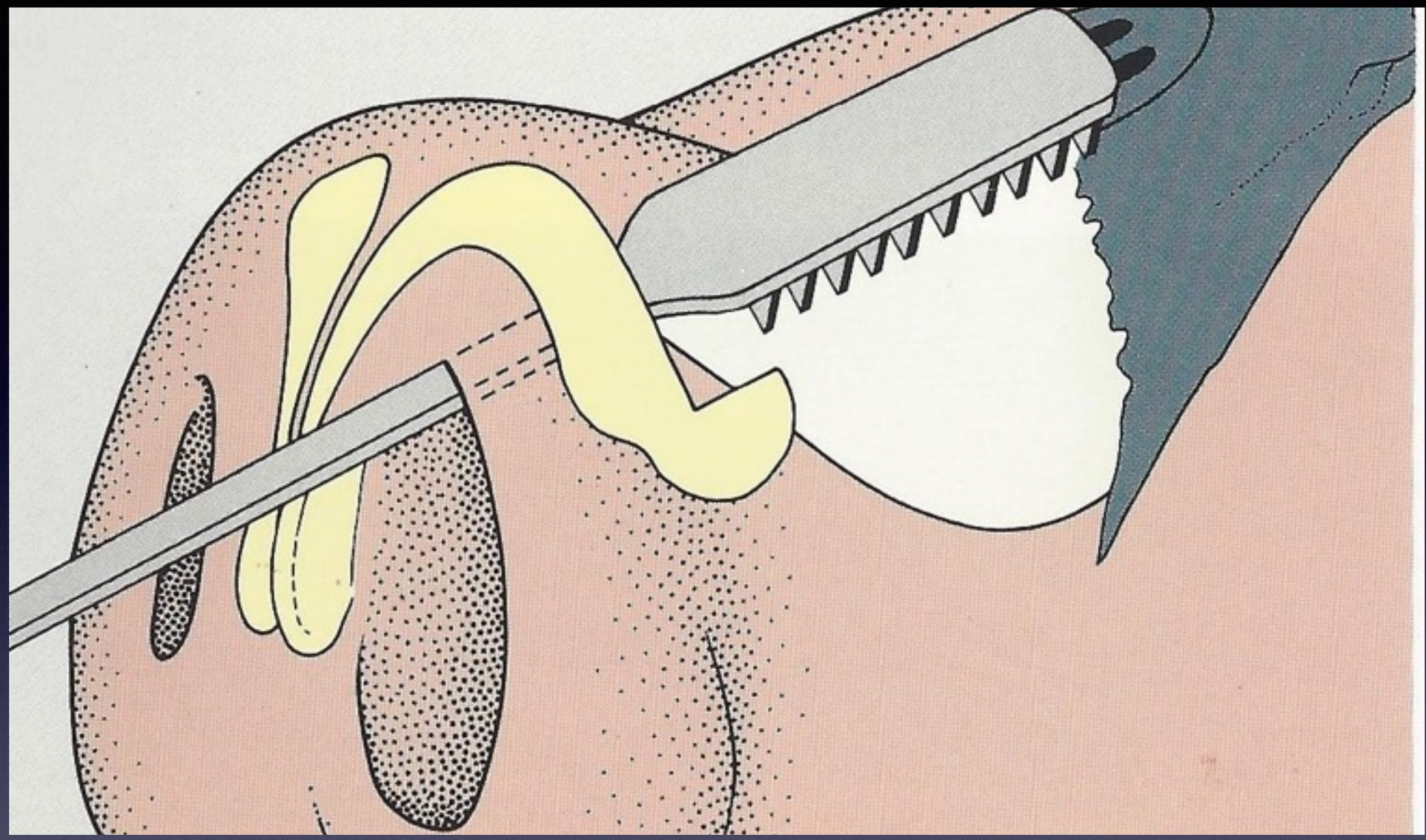
# Elevation of the Columella and/or Nasal Tip



# Elevation of the Columella and/or Nasal Tip



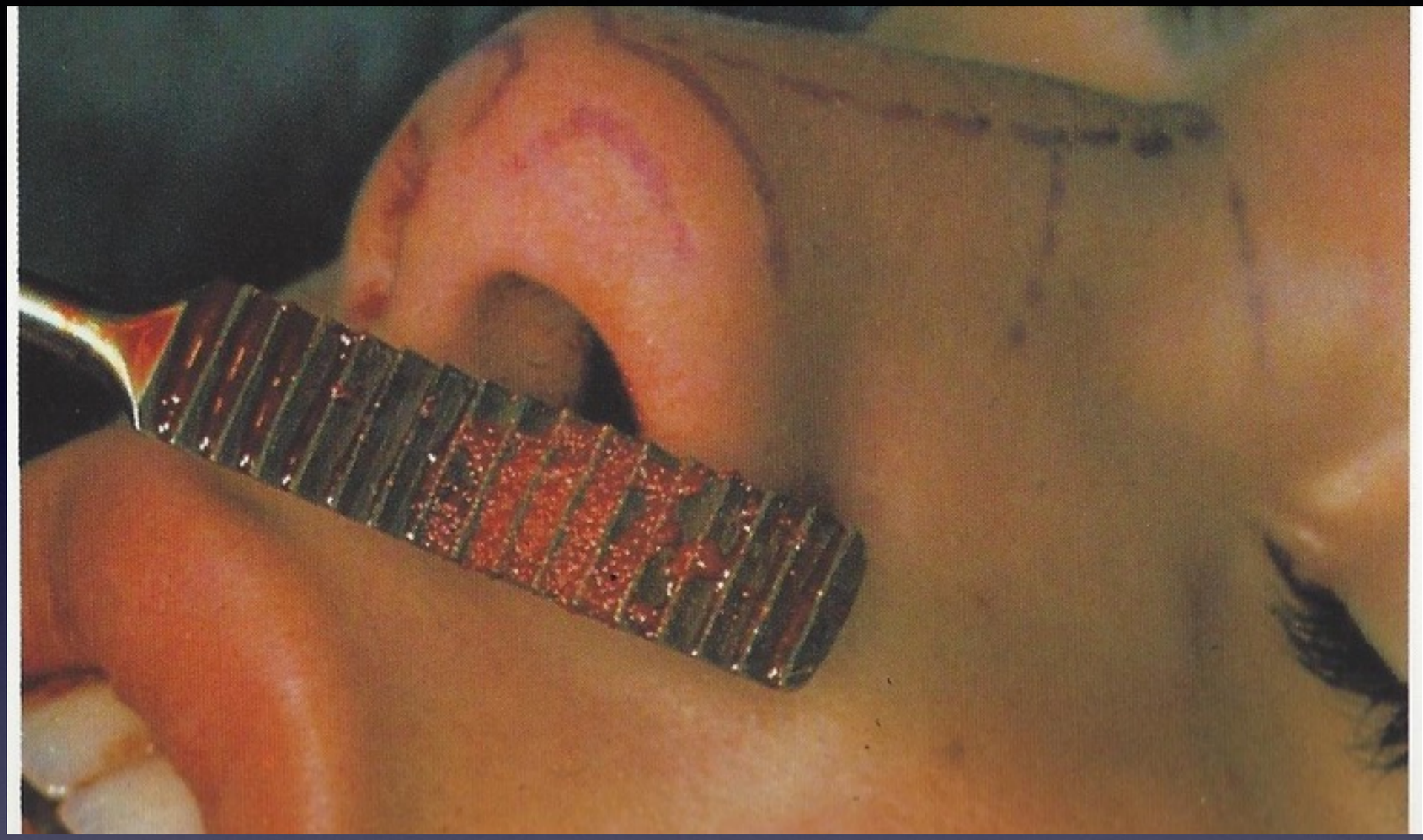
# Elevation of the Columella and/or Nasal Tip



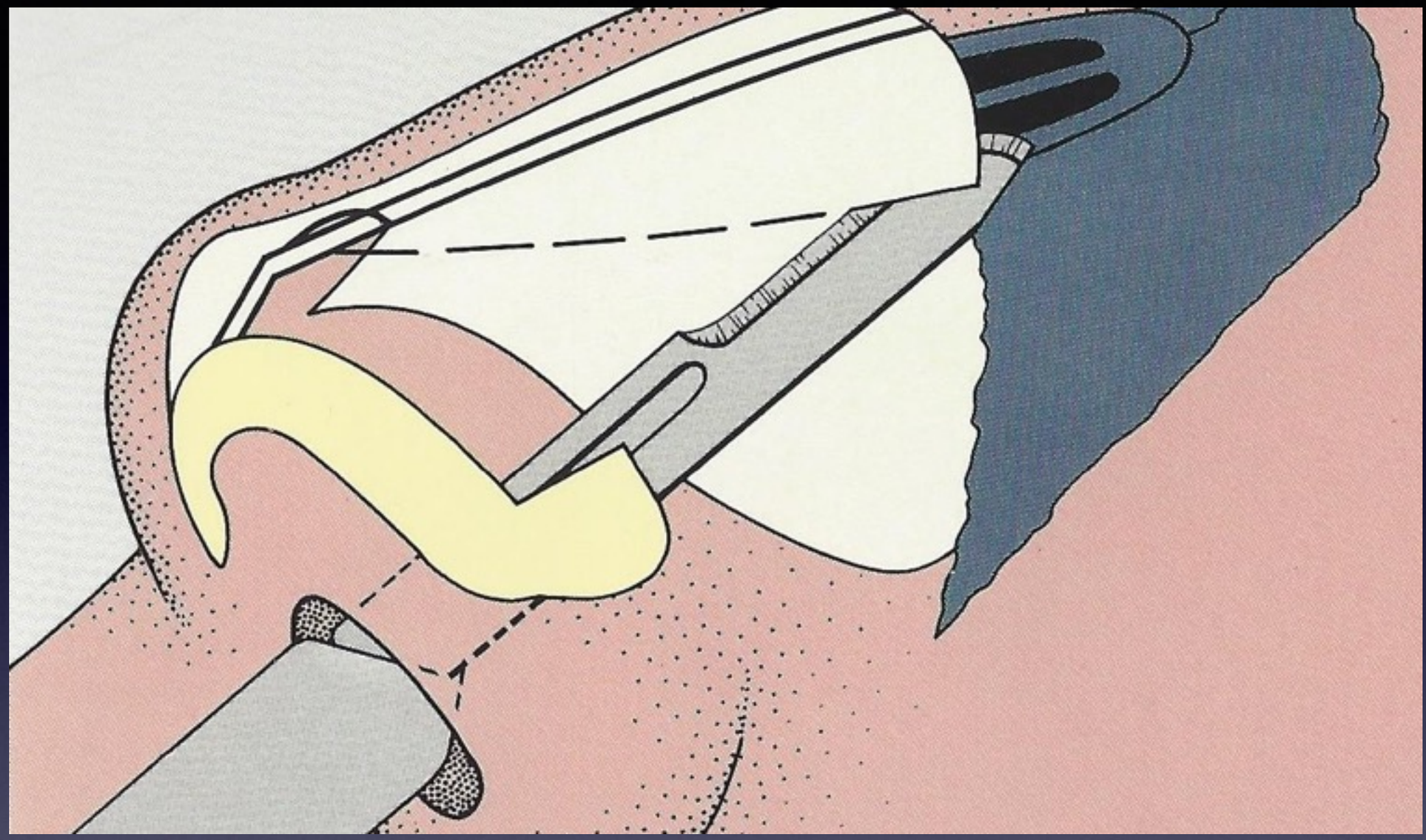
# Nasal Hump Reduction



# Nasal Hump Reduction



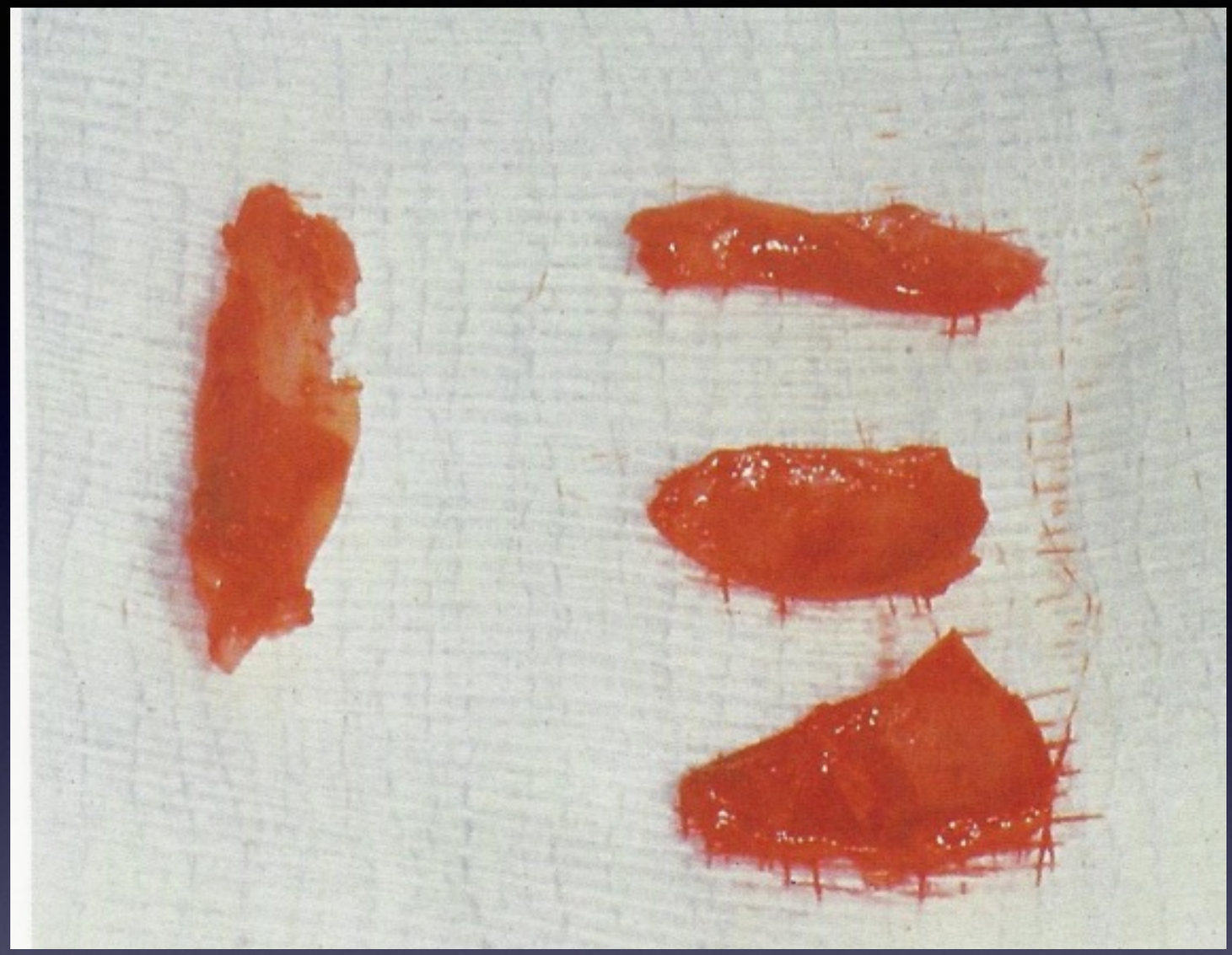
# Nasal Hump Reduction with the Rasp



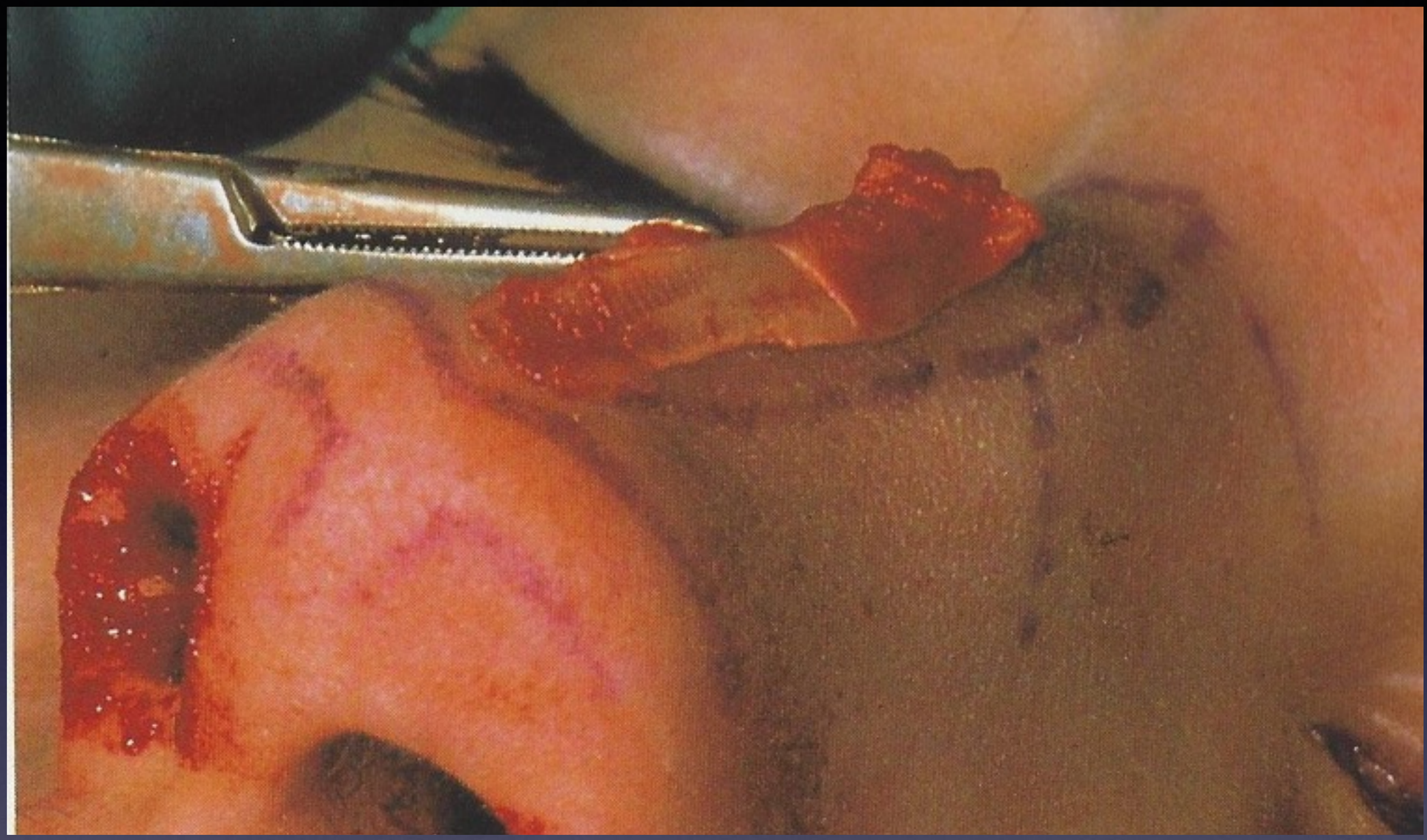
Transection of the Edge of the Cartilaginous Hump and Trimmed



# Nasal Hump Reduction



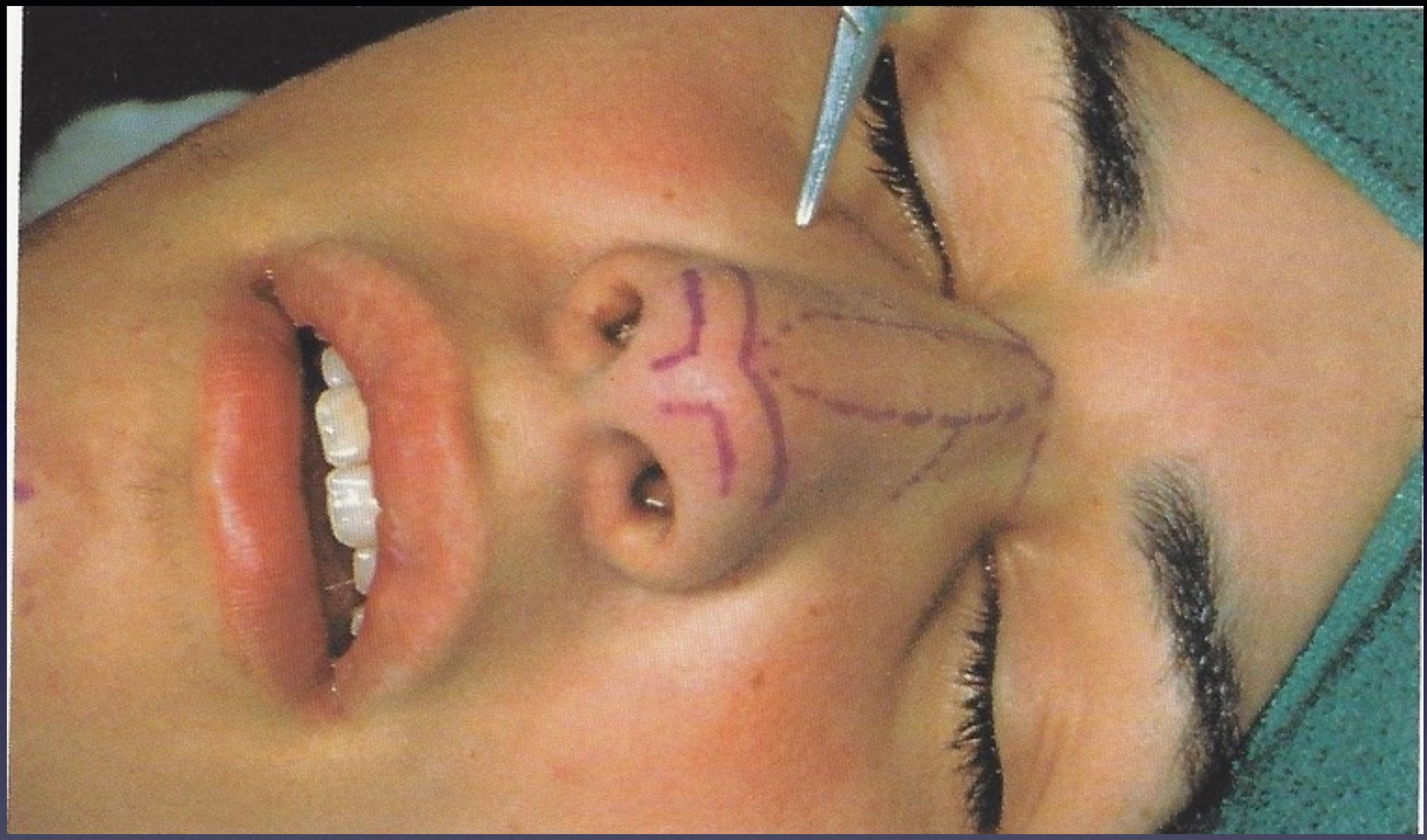
Three Different Cartilages Trimmed



# Nasal Hump Reduction



The Area Should be Curetted



Horizontal Osteotomy Line



Final Result



2004



2016

# Angela Bismarchi

(Modelo Exclusiva)

# Thank You

Dr. Wagner de Moraes
wagnerdemoraes.com